

Supplementary Materials:

## **Recurrence of non-cardiogenic pulmonary edema and sustained hypotension shock in cystic pheochromocytoma**

Jin DAI, Shen-jie CHEN, Bing-sheng YANG, Shu-min LÜ, Min ZHU,  
Yi-fei XU, Jie CHEN, Hong-wen CAI, Wei MAO



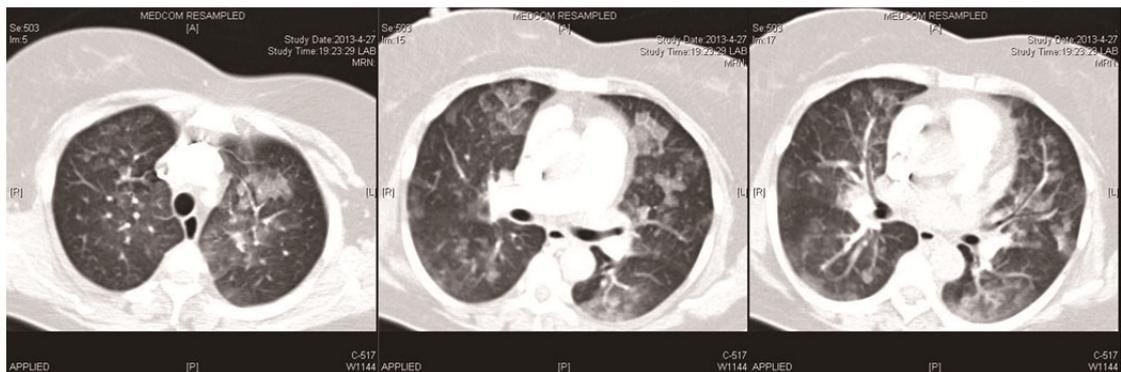

**Fig. S1 Contrast-enhanced computed tomography scan of chest**