



Impact of nodular size on the predictive values of gray-scale, color-Doppler ultrasound, and sonoelastography for assessment of thyroid nodules

Yu-rong HONG¹, Yu-lian WU^{†‡2}, Zhi-yan LUO¹, Ning-bo WU¹, Xue-ming LIU¹

(¹Department of Ultrasound, the Second Affiliated Hospital, School of Medicine, Zhejiang University, Hangzhou 310009, China)

(²Department of General Surgery, the Second Affiliated Hospital, School of Medicine, Zhejiang University, Hangzhou 310009, China)

[†]E-mail: Wuyulian@medmail.com.cn

Received Nov. 8, 2011; Revision accepted Apr. 28, 2012; Crosschecked Aug. 14, 2012

Abstract: Objective: To define the roles of gray-scale, color-Doppler ultrasound, and sonoelastography for the assessment of thyroid nodule to determine whether nodule size affects the differential diagnosis of benign and malignant. Methods: A total of 243 consecutive subjects (214 women, 29 men) with 329 thyroid nodules were examined by gray-scale, color-Doppler ultrasound, and sonoelastography in this prospective study. All patients underwent surgery and the final diagnosis was obtained from histopathological examination. Results: Three hundred and twenty-nine nodules (208 benign, 121 malignant) were divided into small (SNs, 5–10 mm, $n=137$) and large (LNs, >10 mm, $n=192$) nodules. Microcalcifications were more frequent in malignant LNs than in malignant SNs, but showed no significant difference between benign LNs and SNs. Poorly-circumscribed margins were not significantly different between malignant SNs and LNs, but were less frequent in benign LNs than in benign SNs. Among all nodules, marked intranodular vascularity was more frequent in LNs than in SNs. By comparison, shape ratio of anteroposterior to transverse dimensions (A/T) ≥ 1 was less frequent in LNs than in SNs. Otherwise, among all nodules, marked hypoechoogenicity and elasticity score of 4–6 showed no significant difference between LNs and SNs. Conclusions: The predictive values of microcalcifications, nodular margins, A/T ratio, and marked intranodular vascularity depend on nodule size, but the predictive values of echogenicity and elastography do not.

Key words: Ultrasound, Thyroid nodules, Sonoelastography, Nodule size

doi:10.1631/jzus.B1100342

Document code: A

CLC number: R581.3

1 Introduction

Thyroid nodules are very common, with an estimated prevalence ranging from 4% by palpation to 67% by ultrasonography (Ezzat *et al.*, 1994). The detection rate of nonpalpable thyroid nodules in the general population is increasing as a consequence of the widespread use of ultrasound evaluation of the cervical region. Most thyroid nodules are benign,

with 5%–15% being malignant (Frates *et al.*, 2006). In general, thyroid carcinomas are growing slowly and run an indolent course. Although the majority of thyroid carcinomas behave in a benign fashion, a small percentage can lead to regional and distant metastases and even death (Samaan *et al.*, 1992). Thyroid microcarcinoma is defined as thyroid carcinoma with a maximum tumor diameter of 10 mm or less. Malignant involvement is not less frequent in thyroid microcarcinomas than in macrocarcinomas (Pelizzo *et al.*, 2006; Cooper *et al.*, 2009). Clinically, it is essential to identify the malignant nodules in

[†] Corresponding author

© Zhejiang University and Springer-Verlag Berlin Heidelberg 2012

order to establish an optimal therapeutic plan for each patient. Furthermore, early diagnosis and treatment of small tumors may be clinically important; however, an aggressive disease course is rare in incidentally discovered microcarcinomas. Hence, incidental thyroid lesions with a diameter of less than 5 mm should usually be followed up with ultrasound (Pelizzo *et al.*, 2006; Cooper *et al.*, 2009).

Fine-needle aspiration biopsy (FNAB) is considered to be the most reliable diagnostic test for evaluation of thyroid nodules, especially when ultrasound guidance is used (Lee *et al.*, 2002). However, performing FNAB on every thyroid nodule detected by ultrasound is not cost-effective due to the high prevalence of nodules. Ultrasound is the most sensitive test available to detect thyroid lesions (Moon H.C. *et al.*, 2007) and may be used to further characterize thyroid nodules, providing an assessment of risk of malignancy, and thereby narrowing down those nodules which require FNAB. Numerous studies have investigated the sonographic features of nodules as predictors of malignancy (Reading *et al.*, 2005; Hoang *et al.*, 2007; Moon W.J. *et al.*, 2008). Although individual sonographic features may be of limited value, when multiple signs of thyroid malignancy appear in combination, it is possible to make accurate predictions (Kim *et al.*, 2002; Ahn *et al.*, 2010). However, whether the diagnostic accuracy of these features may be dependent on nodular size has not been fully investigated.

Sonoelastography is based on the principle that when body tissues are compressed, the softer parts deform more easily than the harder parts (Khaled *et al.*, 2006). Preliminary results of sonoelastography have shown an excellent differentiation of variable hardness of thyroid nodules when compared to histopathology (Lyshchik *et al.*, 2005; Rago *et al.*, 2007; Asteria *et al.*, 2008; Dighe *et al.*, 2008; Rubaltelli *et al.*, 2009; Bojunga *et al.*, 2010). Whether elastographic measurement can give reliable results in nodules less than 10 mm is not clear.

The purpose of this study was to define the roles of gray-scale, color-Doppler ultrasound, and sonoelastography for assessment of thyroid nodules to determine if nodule size affects differential diagnosis of benign and malignant using histopathology as the reference standard.

2 Subjects and methods

2.1 Patients

The study was conducted with the approval of the institutional review board of Zhejiang University, China. All patients provided informed consent to participate in the study.

A total of 663 consecutive patients with both palpable and nonpalpable nodules who had undergone thyroid ultrasound between November 2008 and September 2010 were considered for the study. Only 283 patients who underwent surgery and pathological evaluation were included. The indications for surgery included the following reasons: suspicious ultrasound malignant findings ($n=159$), compression symptoms or cosmetic reasons (large goiter) ($n=85$), and the patients' desires ($n=39$). The final diagnosis was based on the results of histopathologic examination of resected specimens.

As for thyroid nodules, the inclusion criterion was the presence of single or multiple thyroid nodules larger than 5 mm. The exclusion criteria were: (1) nodules with cystic portion $>50\%$; (2) nodules in which ultrasound revealed the presence of calcified shell; (3) nodules which could not be clearly distinguishable from other nodules present in the thyroid.

Thus, a total of 243 patients with 329 thyroid nodules were enrolled in this study. There were 214 women and 29 men with a mean age of (45.3 ± 12.7) years (range: 17–76 years).

2.2 Conventional ultrasound and sonoelastography

Both conventional sonography and sonoelastography were performed using EUB-8500 or HI VISION 900 US system machines (Hitachi Medical, Tokyo, Japan) and 6–13 MHz linear array transducer. All examinations were performed by the same investigator with ten years of experience in thyroid ultrasound.

All selected thyroid nodules were assessed by conventional gray-scale and color-Doppler ultrasound. The echogenicity of the nodules was classified into four categories: marked hypoechogenicity, hypoechogenicity, isoechogenicity, and hyperechogenicity. The marked hypoechogenicity was defined as low echogenicity compared with the surrounding strap muscles. The hypoechogenicity, isoechogenicity, and hyperechogenicity were defined according to

the comparative echogenicity between the thyroid parenchyma and the nodule. Shape was assessed as the ratio of anteroposterior (A) to transverse (T) dimensions ($A/T \geq 1$ or < 1). The margin of the nodule was described as (1) well-circumscribed when the boundary of the nodule was well-defined or the contour of the nodule was smooth and rounded; or (2) poorly-circumscribed when the boundary of the nodule was ill-defined or the contour of the nodule was irregular with jagged edges. Calcification within the nodule was classified into four categories: no calcification, microcalcification, large and dense calcification, and rim calcification. Microcalcification was defined as hyperechoic spots less than 2 mm with or without acoustic shadowing. The component of the nodule was classified as solid (solid portion $> 90\%$), predominantly solid (solid portion $> 50\%$), predominantly cystic (cystic portion $> 50\%$), and cystic (cystic portion $> 90\%$). The presence and the pattern of blood flow evaluated by color-Doppler imaging were classified as follows: no vascularity-defined as no color-Doppler flow in the periphery or within the nodule; peripheral vascularity-defined as flow in the peripheral position and absent or slight flow in the central part of the nodule; marked intranodular vascularity-defined as more flow in the central part of the nodule than at the periphery.

Sonoelastography was performed after the conventional sonographic examination by the same investigator. With the use of sonoelastographic mode, the probe was placed on the neck with light pressure, and an elastographic region of interest (ROI) was positioned by the operator that included the nodule and sufficient surrounding thyroid tissue to be evaluated. To keep the strain distribution uniform, the probe was pressed to the area with a frequency of 2 to 3 times per second during the cycle of compressing-decompressing in elastography. The level of the pressure was indicated by a 5-point scale meter, which was displayed in real time on the screen. A scale of 2 to 4 was indicative of correct compression. The real-time elastogram was displayed over the gray-scale imaging in a color-coded map: highly elastic tissues (soft) appear in red, less elastic tissues (hard) appear in blue, and intermediate degrees of elastic tissues are shown in green. The sonoelastogram was considered to be reliable only when the elastographic image displayed over the B-mode continued for at least 5 s with the illuminated indicator showing a value between 2 and 4. In our study, the characteristics of thyroid nodules on sonoelastogram were categorized into 6 patterns (i.e., elasticity scores 1–6). Fig. 1 demonstrates the features of each pattern.

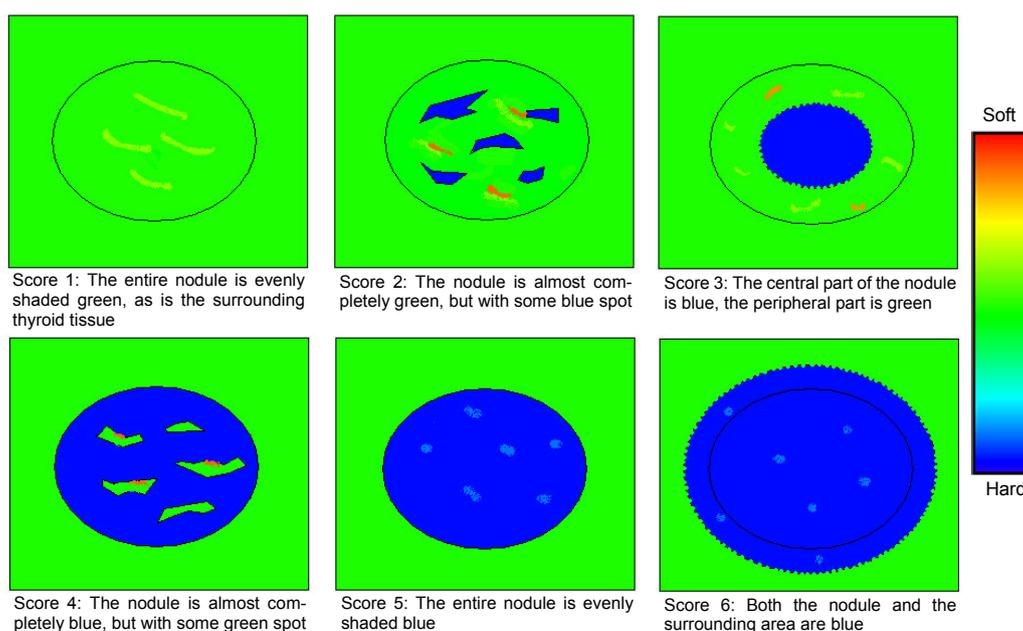

Fig. 1 Schematic representation of the general appearance of thyroid nodules for elasticity scores of 1–6

2.3 Statistical analysis

The software package SPSS for Windows 13.0 (SPSS Inc., Chicago, IL, USA) was used for statistical data analysis. Each of the ultrasound features was analyzed to determine its association with a benign vs. malignant diagnosis. A Student's *t*-test was used for comparison of quantitative variables. To assess the diagnostic values of conventional ultrasound and sonoelastography compared with the histopathologic results, cross-table tests were carried out. The diagnostic sensitivity, specificity, positive predictive value (PPV), and negative predictive value (NPV) were calculated. To summarize the overall performance, the areas under the receiver operating characteristic curve (A_z) were calculated and compared for the two techniques. *P*-value of less than 0.05 was considered to be statistically significant.

3 Results

Two-hundred and forty-three patients with 329 thyroid nodules were successfully evaluated by gray-scale, color-Doppler ultrasound, and sonoelastography. All thyroid nodules were confirmed histologically by means of surgery. There were 208 benign (63%) and 121 malignant (37%) nodules. In the 67 patients having multiple thyroid lesions, 14 patients had multiple malignant nodules, 46 had multiple benign nodules, and 7 had both multiple benign and malignant nodules. The diagnoses of malignancy included papillary carcinoma ($n=116$), follicular carcinoma ($n=2$), anaplastic carcinoma ($n=1$), and medullary carcinoma ($n=2$). The diagnoses of benign nodules included nodular goiter ($n=187$), Hashimoto's thyroiditis ($n=9$), subacute thyroiditis ($n=5$),

follicular adenoma ($n=4$), and atypical adenoma ($n=3$). The mean maximal diameter of the malignant nodules ((14.2 ± 9.4) mm, range from 5 to 50 mm) was significantly smaller than that of the benign nodules ((16.6 ± 11.8) mm, range from 5 to 54 mm) ($P=0.002$).

3.1 Ultrasound features of nodules vs. nodule size

To evaluate the relationship between nodule size and ultrasound features, a cutoff of 10 mm was set as a criterion for dividing small and large nodules. Based on the pathologic findings, there were 137 small nodules (SNs) (malignant 60, benign 77) and 192 large nodules (LNs) (malignant 61, benign 131). The findings of ultrasound features in malignant and benign nodules within SN and LN groups are shown in Table 1.

Among malignant nodules, the ultrasound findings of microcalcification and marked intranodular vascularity were more commonly observed in LNs (71% and 39%, respectively) than in SNs (50% and 18%, $P=0.021$ and $P=0.010$, respectively). In addition, the ratio of $A/T\geq 1$ in malignant nodules showed less frequency in LNs than in SNs (8% vs. 48%, $P<0.001$). Other ultrasound features (poorly-circumscribed margin, marked hypoechogenicity, elasticity score of 4–6) showed no significant difference between malignant LNs and SNs. Among benign nodules, the ultrasound findings of poorly-circumscribed margin and $A/T\geq 1$ were less commonly observed in LNs (16% and 2%, respectively) than in SNs (29% and 9%, $P=0.042$ and $P=0.032$, respectively). In contrast, marked intranodular vascularity in benign nodules showed more frequency in LNs than in SNs (19% vs. 5%, $P<0.001$). Other ultrasound features (marked hypoechogenicity, microcalcification, elasticity score of 4–6) showed no significant difference between benign LNs and SNs.

Table 1 Frequency of suspicious ultrasound features in malignant and benign nodules according to nodular size

Characteristics	n_m			n_b		
	d 5–10 mm ($n=60$)	$d>10$ mm ($n=61$)	<i>P</i>	d 5–10 mm ($n=77$)	$d>10$ mm ($n=131$)	<i>P</i>
Poorly-circumscribed margin	56 (93%) ^a	54 (89%)	0.362	22 (29%)	21 (16%)	0.042
Marked hypoechogenicity	35 (58%)	42 (69%)	0.233	7 (9%)	9 (7%)	0.564
Microcalcification	30 (50%)	43 (71%)	0.021	10 (13%)	7 (5%)	0.080
$A/T\geq 1$	29 (48%)	5 (8%)	<0.001	7 (9%)	2 (2%)	0.032
Marked intranodular vascularity	11 (18%)	24 (39%)	0.010	4 (5%)	25 (19%)	0.001
Elasticity score of 4–6	54 (90%)	57 (93%)	0.496	14 (18%)	26 (20%)	0.770

n_m : number of malignant; n_b : number of benign; d : diameter. ^aData are expressed as n (%)

3.2 Diagnostic accuracy of ultrasound features for malignant nodules

The diagnostic accuracy of the ultrasound features was evaluated separately for SNs and LNs (Table 2). For both SNs and LNs, the presence of marked hypoechogenicity, microcalcification, A/T \geq 1 ratio, and marked intranodular vascularity had a specificity of 87%–98% and a sensitivity of 8%–70%. In contrast, the elasticity score of 4–6 and poorly-circumscribed margin had a specificity of 71%–80% and a sensitivity of 89%–93%. The feature with the highest A_z was the elasticity score of 4–6 (0.859 in SNs, 0.868 in LNs). The A_z of the elasticity score of 4–6 was significantly greater than that of the poorly-circumscribed margin (0.824 in SNs, $P=0.001$; 0.862 in LNs, $P=0.011$, respectively).

The distribution of elasticity scores in thyroid nodules is shown in Table 3. Among malignant nodules, 90% (54/60) of SNs and 93% (57/61) of LNs had a score of 4–6. Among benign nodules, 82% (63/77) of SNs and 80% (105/131) of LNs had a score of 1–3 (Fig. 2). All the nodules with a score of 6 were malignant (Fig. 3). As for subacute thyroiditis, 4 had a score of 4, 1 had a score of 5 (Fig. 4).

4 Discussion

There is a general agreement that ultrasound features indicating a high risk for malignancy should be an indication for an FNAB and even further treatment such as surgery. Ultrasound features predictive of malignant nodules include the presence of irregular margins, marked hypoechogenicity, microcalcifications, taller-than-wide shape, and intranodular vascularity (Kim *et al.*, 2002; Hoang *et al.*, 2007; Moon W.J. *et al.*, 2008; Cooper *et al.*, 2009; Ahn *et al.*, 2010).

Ultrasound evaluation of the border of a thyroid nodule can be classified as well-defined or ill-defined. Furthermore, nodules can be classified according to their contours as either smooth and rounded or irregular and microlobulated (Hoang *et al.*, 2007). An ill-defined and irregular or microlobulated margin is suggestive of malignancy, but the sensitivity (48.3%–84.4%) and specificity (81%–97.6%) are variable (Kim *et al.*, 2002; Papini *et al.*, 2002; Cappelli *et al.*, 2006; Hoang *et al.*, 2007; Moon W.J. *et al.*, 2008; Ahn *et al.*, 2010). Some investigators have suggested an ill-defined margin as the criterion for the discrimination of malignant from benign nodules

Table 2 Diagnostic accuracy of ultrasound findings for malignant nodules according to nodular size

Characteristics	n_m	n_b	S_1 (%)	S_2 (%)	PPV (%)	NPV (%)	A (%)	A_z	OR	P
<i>d</i> 5–10 mm ($n=137$)	60	77								
Poorly-circumscribed margin	56	22	93	71	72	93	81	0.824	35.0	<0.001
Marked hypoechogenicity	25	7	42	91	78	67	69	0.663	7.14	<0.001
Microcalcification	30	10	50	87	75	69	71	0.685	6.70	<0.001
A/T \geq 1	29	7	48	91	81	69	72	0.696	9.36	<0.001
Marked intranodular vascularity	11	4	18	95	73	60	61	0.566	4.10	0.015
Elasticity score \geq 4	54	14	90	82	79	91	85	0.859	40.5	<0.001
<i>d</i> >10 mm ($n=192$)	61	131								
Poorly-circumscribed margin	54	21	89	84	72	94	85	0.862	40.41	<0.001
Marked hypoechogenicity	19	9	31	93	68	74	73	0.621	6.132	<0.001
Microcalcification	43	7	70	95	86	87	87	0.826	42.32	<0.001
A/T \geq 1	5	2	8	98	71	70	70	0.533	5.76	0.022
Marked intranodular vascularity	24	25	39	81	49	74	68	0.601	2.75	0.003
Elasticity score \geq 4	57	26	93	80	69	96	84	0.868	57.55	<0.001

n_m : number of malignant; n_b : number of benign; *d*: diameter; S_1 : sensitivity; S_2 : specificity; PPV: positive predictive value; NPV: negative predictive value; A : accuracy; A_z : the areas under the receiver operating characteristic curve; OR: odds ratio

Table 3 Distribution of elasticity scores in thyroid nodules

Elasticity score	n_m		n_b	
	d 5–10 mm ($n=60$)	$d > 10$ mm ($n=61$)	d 5–10 mm ($n=77$)	$d > 10$ mm ($n=131$)
1	2	0	26	9
2	3	2	29	94
3	1	2	8	2
4	14	26	5	21
5	32	24	9	5
6	8	7	0	0

n_m : number of malignant; n_b : number of benign; d : diameter

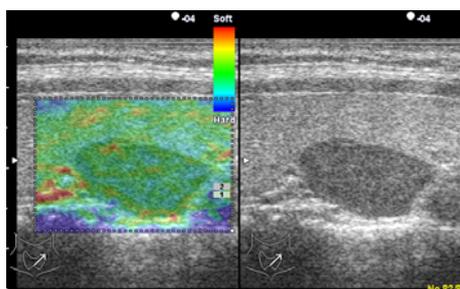

**Fig. 2** Adenomatoid nodule in a 35-year-old woman

Left: real-time elastogram of the nodule in the left lobe of the thyroid shows completely elastic (score 1). Right: gray-scale sonogram of the nodule shows hypoechoic and well-circumscribed margin

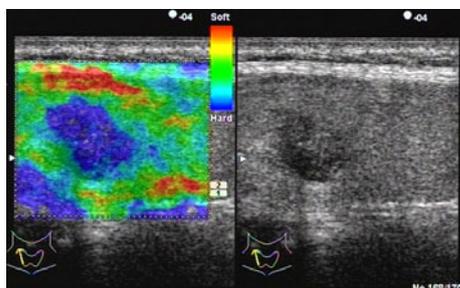

**Fig. 3** Papillary carcinoma in a 35-year-old woman

Left: real-time elastogram of the nodule in the right lobe of the thyroid shows anelastic in the nodule and surrounding tissues (score 6). Right: gray-scale sonogram of the nodule shows hypoechoic and poorly-circumscribed margin

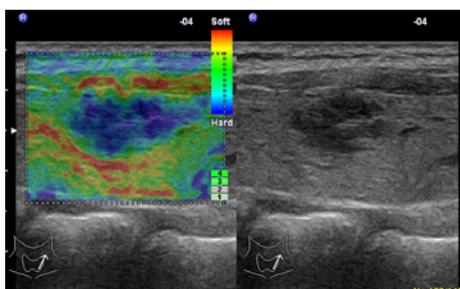

**Fig. 4** Subacute thyroiditis in a 40-year-old woman

Left: real-time elastogram of the nodule in the right lobe of the thyroid shows anelastic (score 5). Right: gray-scale sonogram of the nodule shows marked hypoechoic and poorly-circumscribed margin

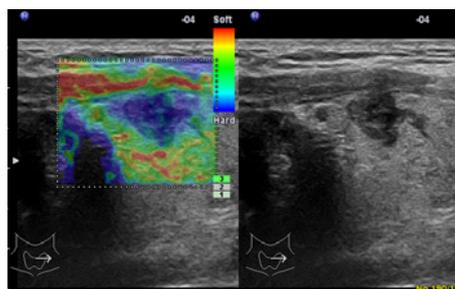

**Fig. 5** Papillary carcinoma in a 41-year-old man

Left: real-time elastogram of the nodule in the right lobe of the thyroid shows anelastic in the nodule and surrounding tissues (score 6). Right: gray-scale sonogram of the nodule shows marked hypoechoic and irregular, microlobulated margin

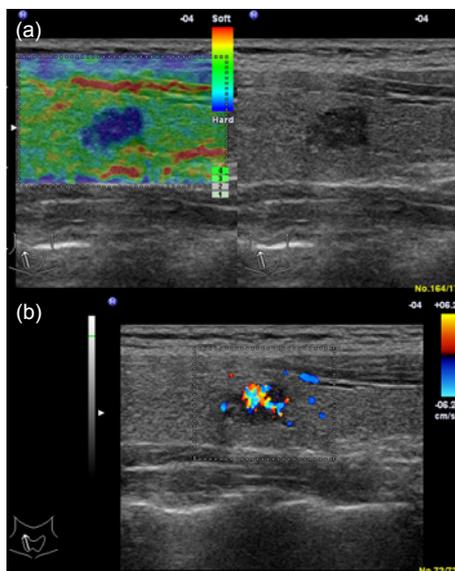

**Fig. 6** Papillary carcinoma in a 31-year-old woman

(a) Left: real-time elastogram of the nodule in the right lobe of the thyroid shows anelastic (score 5). Right: gray-scale sonogram of the nodule shows marked hypoechoic and poorly-circumscribed margin. (b) In color-Doppler ultrasound it shows marked intranodular vascularity

(Cappelli *et al.*, 2006; Dighe *et al.*, 2008), others have suggested an irregular or microlobulated margin as the criterion (Kim *et al.*, 2002; Papini *et al.*, 2002; Ahn *et al.*, 2010). Poor interobserver agreement when assessing margins may account for these discordant findings. An irregular and microlobulated contour is thought to be the hallmark of thyroid papillary cancers as the neoplastic thyroid follicular epithelia undergo disorganized growth, resulting in an irregular or lobulated appearance. An ill-defined margin may be associated with minimal marginal tumor infiltration of malignancy. Both characteristics suggest malignant infiltration of adjacent thyroid parenchyma with

no pseudocapsule formation (Kim *et al.*, 2002; Reading *et al.*, 2005; Hoang *et al.*, 2007). In our study, a poorly-circumscribed, ill-defined or irregular and microlobulated margin (Figs. 5 and 6), was found in 91% of malignant nodules and 21% of benign nodules. The sensitivity increased to 93% in SNs and 89% in LNs, the specificity was 71% in SNs and 84% in LNs, and accuracy exceeded 80%. The frequency of this characteristic had no significant difference between malignant LNs and SNs, but it was less frequent in benign LNs than in benign SNs.

Malignant nodules are typically hypoechogenic when compared with normal thyroid parenchyma; however, nearly 50% of benign nodules also have this appearance. The hypoechogenicity of thyroid nodules is not a reliable sign of malignancy since the specificity and PPV are low (Kim *et al.*, 2002; Wienke *et al.*, 2003; Moon W.J. *et al.*, 2008). Some studies have observed that marked hypoechogenicity was highly specific for diagnosing malignant nodules, but with low sensitivity. In this study, our findings are in accordance with previous studies. In addition, we also find that the predictive ability of marked hypoechogenicity was not relevant to nodular size.

Microcalcification is one of the most specific features of thyroid malignancy with a specificity of 71.0%–98.8% (Kakkos *et al.*, 2000; Khoo *et al.*, 2002; Kim *et al.*, 2002; Papini *et al.*, 2002; Reading *et al.*, 2005; Cappelli *et al.*, 2006; Hoang *et al.*, 2007; Moon W.J. *et al.*, 2008; Ahn *et al.*, 2010). In histopathology, microcalcification is thought to represent psammoma bodies, which are 10–100 μm round laminar crystalline calcific deposits. Psammoma bodies are a typical finding in papillary carcinoma (Reading *et al.*, 2005). In this study, microcalcifications were more commonly observed in malignant LNs than in malignant SNs. This result was similar to that of the Moon W.J. *et al.* (2008)'s study. However, in our study no significant difference was observed between benign LNs and SNs. Microcalcifications had a specificity of 87% and a sensitivity of 50% in SNs. In the LN group, the specificity increased to 95%, and the sensitivity increased to 70%. Therefore, microcalcifications may be more predictive of malignancy in LNs than in SNs.

The ratio of the nodular shape $A/T \geq 1$ is a reportedly characteristic and very specific feature of malignant thyroid nodules (Kim *et al.*, 2002; Hoang *et al.*, 2007; Moon W.J. *et al.*, 2008; Ahn *et al.*, 2010).

This appearance may be due to the fact that malignant nodules grow across normal tissue planes, while benign nodules grow parallel to normal tissue planes (Kim *et al.*, 2002; Hoang *et al.*, 2007). In our study, we found that this feature was more sensitive in SNs than in LNs. Nearly 48% of malignant nodules with the maximal diameter not exceeding 10 mm had this feature, but only 8% of malignant nodules with the maximal diameter exceeding 10 mm had this feature.

There are many reports that have evaluated the diagnostic performance of Doppler ultrasound in the assessment of thyroid tumors. Some authors claimed that intranodular vascularity is useful for differentiating benign from malignant thyroid nodules (Papini *et al.*, 2002; Chammas *et al.*, 2005; Appetecchia and Solivetti, 2006), while others disagreed (Algin *et al.*, 2010; Moon H.J. *et al.*, 2010). Three main factors may account for this variability. First, lack of a standardized definition of vascularity patterns leads to a lack of objectivity. Some studies defined intranodular vascularity as blood flow within the nodule and neglected blood flow at the periphery (Papini *et al.*, 2002; Moon H.J. *et al.*, 2010), while other studies defined intranodular vascularity as more flow in the nodule than in the surrounding thyroid gland and more flow in the central part of the nodule than at the periphery (Chammas *et al.*, 2005; Rago *et al.*, 2007). Second, the sensitivity of Doppler ultrasound is affected by technical parameters such as settings of the wall filter, nodule depth, and pulse repetition frequency. Power Doppler imaging may be more sensitive than color-Doppler ultrasound for detecting the slow flow of small vessels (Moon W.J. *et al.*, 2008). Finally, the participants were quite heterogeneous across studies. Some authors only investigated thyroid nodules larger than 10 mm (Brunese *et al.*, 2008). In our study, we defined marked intranodular vascularity as more flow in the central part of the nodule than at the periphery (Fig. 6b), which resulted in a high specificity but a very low sensitivity. We found that the diagnostic accuracy was dependent on tumor size, in which marked intranodular vascularity was more commonly observed in LNs than in SNs in both malignant and benign nodules.

Recent studies demonstrated that ultrasound-based elastography could improve detection of malignant thyroid nodules with a high sensitivity and good specificity (Lyshchik *et al.*, 2005; Rago *et al.*, 2007;

Asteria *et al.*, 2008; Dighe *et al.*, 2008; Rubaltelli *et al.*, 2009; Bojunga *et al.*, 2010). In our study, the NPV of sonoelastography was 91% in SNs and 96% in LNs, which could be useful in determining which nodules could be safely observed without biopsy. An elasticity score of 6 was observed exclusively in malignant nodules. If these findings are confirmed in larger series, a score of 6 may be used as a reliable indicator for nodule biopsy. The A_z values of the sonoelastography in LNs and SNs were superior to those of other ultrasound features. As for nodule size, Rago *et al.* (2007) reported that the predictive ability of sonoelastographic measurement was independent of nodular size, with a sensitivity and specificity of 100% being observed in 9 nodules sizing from 8 to 10 mm. However, the sample size was too small to make an accurate conclusion. In our study, the distribution of elasticity scores showed no significant difference between malignant and benign in both LNs and SNs, and the predictive ability of sonoelastography was independent of nodular size.

As with any imaging technique, sonoelastography has its limitations. The elasticity of soft tissues depends to a large extent on their molecular building blocks (fat, collagen, etc.), and on the microscopic and macroscopic structural organization of these blocks (Ko *et al.*, 2006). Pathologic changes are generally correlated with changes in tissue stiffness. Some benign nodules, such as subacute thyroiditis, nodules with coarse calcification or fibrosis, may have increased stiffness (Rago *et al.*, 2007; Asteria *et al.*, 2008; Hong *et al.*, 2009; Rubaltelli *et al.*, 2009; Bojunga *et al.*, 2010). Thus, the false-positive results may increase, resulting in a specificity decrease. In the present study, the NPV was high (91% in SNs, 96% in LNs), but the PPV was moderate (79% in SNs, 69% in LNs). Second, not all nodules are amenable to sonoelastography. Sonoelastography cannot be performed on nodules with peripheral rim calcification, nodules with a large cystic component, nodules with a diameter of <5 mm and coalescent nodules (Lyshchik *et al.*, 2005; Rago *et al.*, 2007; Asteria *et al.*, 2008; Dighe *et al.*, 2008; Hong *et al.*, 2009; Rubaltelli *et al.*, 2009; Bojunga *et al.*, 2010; Kagoya *et al.*, 2010). Third, the overall quality of sonoelastography is dramatically affected by the decorrelation noise caused by the out-of-plane motion of the examined lesion under compression and the pulsation of the

carotid artery (Lyshchik *et al.*, 2005; Asteria *et al.*, 2008; Rubaltelli *et al.*, 2009; Bojunga *et al.*, 2010). In addition, the neck contains a wide range of structures in relatively narrow compartments. Therefore, elastographic imaging of the thyroid gland will require more training to achieve optimal images for diagnosis (Hong *et al.*, 2009; Kagoya *et al.*, 2010).

There are several limitations in this study. First, since 116 of 121 (96%) malignancies were papillary thyroid carcinoma, this study predominantly reflects sonographic and sonoelastographic features of papillary thyroid carcinoma. Second, all sonographic evaluations were performed by one investigator, so we were unable to investigate interobserver agreement for the diagnosis of malignant thyroid nodules using conventional B-mode ultrasound and real-time freehand ultrasound elastography. Park *et al.* (2009) suggested that conventional ultrasound features such as echogenicity, margin, and elastography do not present reliable interobserver agreement for the diagnosis of malignant thyroid nodules. Third, the general applicability of this study is limited due to selection bias since not all nodules were FNAB. This study included patients referred for surgery and had a high percentage of malignant thyroid nodules (37%). Most studies show an incidence of malignancy of 2%–5% in nodules selected for biopsy, with a much lower incidence in unselected nodules (Cooper *et al.*, 2006).

In conclusion, the predictive values of microcalcifications, nodular margins, A/T ratio, and marked intranodular vascularity depend on nodule size, but the predictive values of echogenicity and elastography do not.

References

- Ahn, S.S., Kim, E.K., Kang, D.R., Lim, S.K., Kwak, J.Y., Kim, M.J., 2010. Biopsy of thyroid nodules: comparison of three sets of guidelines. *Am. J. Roentgenol.*, **194**(1):31-37. [doi:10.2214/AJR.09.2822]
- Algin, O., Algin, E., Gokalp, G., Ocakoğlu, G., Erdoğan, C., Saraydaroglu, O., Tuncel, E., 2010. Role of Duplex power Doppler ultrasound in differentiation between malignant and benign thyroid nodules. *Korean J. Radiol.*, **11**(6):594-602. [doi:10.3348/kjr.2010.11.6.594]
- Appetecchia, M., Solivetti, F.M., 2006. The association of colour flow Doppler sonography and conventional ultrasonography improves the diagnosis of thyroid carcinoma. *Horm. Res.*, **66**(5):249-256. [doi:10.1159/000096013]

- Asteria, C., Giovanardi, A., Pizzocaro, A., Cozzaglio, L., Morabito, A., Somalvico, F., Zoppo, A., 2008. US-elastography in the differential diagnosis of benign and malignant thyroid nodules. *Thyroid*, **18**(5):523-531. [doi:10.1089/thy.2007.0323]
- Bojunga, J., Herrmann, E., Meyer, G., Weber, S., Zeuzem, S., Friedrich-Rust, M., 2010. Real-time elastography for the differentiation of benign and malignant thyroid nodules: a meta-analysis. *Thyroid*, **20**(10):1145-1150. [doi:10.1089/thy.2010.0079]
- Brunese, L., Romeo, A., Iorio, S., Napolitano, G., Fucili, S., Biondi, B., Vallone, G., Sodano, A., 2008. A new marker for diagnosis of thyroid papillary cancer: B-flow twinkling sign. *J. Ultrasound Med.*, **27**(8):1187-1194.
- Cappelli, C., Castellano, M., Pirola, I., Gandossi, E., de Martino, E., Cumetti, D., Agosti, B., Rosei, E.A., 2006. Thyroid nodule shape suggests malignancy. *Eur. J. Endocrinol.*, **155**(1):27-31. [doi:10.1530/eje.1.02177]
- Chammas, M.C., Gerhard, R., de Oliveria, I.R., Widman, A., de Barros, N., Durazzo, M., Ferraz, A., Cerri, G.G., 2005. Thyroid nodules: evaluation with power Doppler and duplex Doppler ultrasound. *Otolaryngol. Head Neck Surg.*, **132**(6):874-882. [doi:10.1016/j.otohns.2005.02.003]
- Cooper, D.S., Doherty, G., Haugen, B.R., Kloos, R.T., Lee, S.L., Mandel, S.J., Mazzaferri, E.L., McIver, B., Sherman, S.I., Tuttle, R.M., et al., 2006. Management guidelines for patients with thyroid nodules and differentiated thyroid cancer. *Thyroid*, **16**(2):109-142. [doi:10.1089/thy.2006.16.109]
- Cooper, D.S., Doherty, G.M., Haugen, B.R., Kloos, R.T., Lee, S.L., Mandel, S.J., Mazzaferri, E.L., McIver, B., Pacini, F., Schlumberger, M., et al., 2009. Revised American thyroid association management guidelines for patients with thyroid nodules and differentiated thyroid cancer. *Thyroid*, **19**(11):1167-1214. [doi:10.1089/thy.2009.0110]
- Dighe, M., Bae, U., Richardson, M.L., Dubinsky, T.J., Mino-shima, S., Kin, Y., 2008. Differential diagnosis of thyroid nodules with US elastography using carotid artery pulsation. *Radiology*, **248**(2):662-668. [doi:10.1148/radiol.2482071758]
- Ezzat, S., Sarti, D.A., Cain, D.R., Braunstein, G.D., 1994. Thyroid incidentalomas: prevalence by palpation and ultrasonography. *Arch. Intern. Med.*, **154**(16):1838-1840. [doi:10.1001/archinte.154.16.1838]
- Frates, M.C., Benson, C.B., Doubilet, P.M., Kunreuther, E., Contreras, M., Cibas, E.S., Orcutt, J., Moore, F.D.Jr., Larsen, P.R., Marqusee, E., et al., 2006. Prevalence and distribution of carcinoma in patients with solitary and multiple thyroid nodules on sonography. *J. Clin. Endocrinol. Metab.*, **91**(9):3411-3417. [doi:10.1210/jc.2006-0690]
- Hoang, J.K., Lee, W.K., Lee, M., Johnson, D., Farrell, S., 2007. US features of thyroid malignancy: pearls and pitfalls. *Radiographics*, **27**(3):847-860. [doi:10.1148/rg.273065038]
- Hong, Y., Liu, X., Li, Z., Zhang, X., Chen, M., Luo, Z., 2009. Real-time ultrasound elastography in the differential diagnosis of benign and malignant thyroid nodules. *J. Ultrasound Med.*, **28**(7):861-867.
- Kagoya, R., Monobe, H., Tojima, H., 2010. Utility of elastography for differential diagnosis of benign and malignant thyroid nodules. *Otolaryngol. Head Neck Surg.*, **143**(2):230-234. [doi:10.1016/j.otohns.2010.04.006]
- Kakkos, S.K., Scopa, C.D., Chalmoukis, A.K., Karachalios, D.A., Spiliotis, J.D., Harkoftakis, J.G., Karavias, D.D., Androulakis, J.A., Vagenakis, A.G., 2000. Relative risk of cancer in sonographically detected thyroid nodules with calcifications. *J. Clin. Ultrasound*, **28**(7):347-352. [doi:10.1002/1097-0096(200009)28:7<347::AID-JCU5>3.3.CO;2-F]
- Khaled, W., Reichling, S., Bruhns, O.T., Emert, H., 2006. Ultrasonic strain imaging and reconstructive elastography for biological tissue. *Ultrasonics*, **44**(s1):e199-e202. [doi:10.1016/j.ultras.2006.06.007]
- Khoo, M.L., Asa, S.L., Witterick, I.J., Freeman, J.L., 2002. Thyroid calcification and its association with thyroid carcinoma. *Head Neck*, **24**(7):651-655. [doi:10.1002/hed.10115]
- Kim, E.K., Park, C.S., Chung, W.Y., Oh, K.K., Kim, D.I., Lee, J.T., Yoo, H.S., 2002. New sonographic criteria for recommending fine-needle aspiration biopsy of nonpalpable solid nodules of the thyroid. *Am. J. Roentgenol.*, **178**(3):687-691.
- Ko, H.J., Tan, W., Stack, R., Boppart, S.A., 2006. Optical coherence elastography of engineered and developing tissue. *Tissue Eng.*, **12**(1):63-73. [doi:10.1089/ten.2006.12.63]
- Lee, T.I., Yang, H.J., Lin, S.Y., Lee, M.T., Lin, H.D., Braverman, L.E., Tang, K.T., 2002. The accuracy of fine-needle aspiration biopsy and frozen section in patients with thyroid cancer. *Thyroid*, **12**(7):619-626. [doi:10.1089/105072502320288492]
- Lyshchik, A., Higashi, T., Asato, R., Tanaka, S., Ito, J., Mai, J.J., Pellet-Barakat, C., Insana, M.F., Brill, A.B., Saga, T., et al., 2005. Thyroid gland tumor diagnosis at US elastography. *Radiology*, **237**(1):202-211. [doi:10.1148/radiol.2363041248]
- Moon, H.C., Jung, E.J., Park, S.T., Ha, W.S., Choi, S.K., Hong, S.C., Lee, Y.J., Joo, Y.T., Jeong, C.Y., Choi, D.S., et al., 2007. Role of ultrasonography in predicting malignancy in patients with thyroid nodules. *World J. Surg.*, **31**(7):1410-1416. [doi:10.1007/s00268-007-9013-7]
- Moon, H.J., Kwak, J.Y., Kim, M.J., Son, E.J., Kim, E.K., 2010. Can vascularity at Power Doppler US help predict thyroid malignancy? *Radiology*, **255**(1):260-269. [doi:10.1148/radiol.09091284]
- Moon, W.J., Jung, S.L., Lee, J.H., Na, D.G., Baek, J.H., Lee, Y.H., Kim, J., Kim, H.S., Byun, J.S., Lee, D.H., et al., 2008. Benign and malignant thyroid nodules: US differentiation—multicenter retrospective study. *Radiology*, **247**(3):762-770. [doi:10.1148/radiol.2473070944]
- Papini, E., Guglielmi, R., Bianchini, A., Crescenzi, A., Taccogna, S., Nardi, F., Panunzi, C., Rinaldi, R., Toscano, V., Pacella, C.M., 2002. Risk of malignancy in nonpalpable

- thyroid nodules: predictive value of ultrasound and color-Doppler features. *J. Clin. Endocrinol. Metab.*, **87**(5):1941-1946. [doi:10.1210/jc.87.5.1941]
- Park, S.H., Kim, S.J., Kim, E.K., Kim, M.J., Son, E.J., Kwak, J.Y., 2009. Interobserver agreement in assessing the sonographic and elastographic features of malignant thyroid nodules. *Am. J. Roentgenol.*, **193**(5):W416-W423. [doi:10.2214/AJR.09.2541]
- Pelizzo, M.R., Boschin, I.M., Toniato, A., Piotto, A., Bernante, P., Pagetta, C., Rampin, L., Rubello, D., 2006. Papillary thyroid microcarcinoma (PTMC): prognostic factors, management and outcome in 403 patients. *Eur. J. Surg. Oncol.*, **32**(10):1144-1148. [doi:10.1016/j.ejso.2006.07.001]
- Rago, T., Santini, F., Scutari, M., Pinchera, A., Vitti, P., 2007. Elastography: new developments in ultrasound for predicting malignancy in thyroid nodules. *J. Clin. Endocrinol. Metab.*, **92**(8):2917-2922. [doi:10.1210/jc.2007-0641]
- Reading, C.C., Charboneau, J.W., Hay, I.D., Sebo, T.J., 2005. Sonography of thyroid nodules: a "classic pattern" diagnostic approach. *Ultrasound Q*, **21**(3):157-165. [doi:10.1097/01.ruq.0000174750.27010.68]
- Rubaltelli, L., Stramare, R., Tregnani, A., Scagliori, E., Cecchelerio, E., Mannucci, M., Gallinaro, E., Beltrame, V., 2009. The role of sonoelastography in the differential diagnosis of neck nodules. *J. Ultrasound*, **12**(3):93-100. [doi:10.1016/j.jus.2009.05.001]
- Samaan, N.A., Schultz, P.N., Hickey, R.C., Goepfert, H., Haynie, T.P., Johnston, D.A., Ordonz, N.G., 1992. The results of various modalities of treatment of well differentiated thyroid carcinomas: a retrospective review of 1559 patients. *J. Clin. Endocrinol. Metab.*, **75**(3):714-720. [doi:10.1210/jc.75.3.714]
- Wienke, J.R., Chong, W.K., Fielding, J.R., Zou, K.H., Mittelstaedt, C.A., 2003. Sonographic features of benign thyroid nodules: interobserver reliability and overlap with malignancy. *J. Ultrasound Med.*, **22**(10):1027-1031.

Recommended paper related to this topic

Five-year longitudinal evaluation of quality of life in a cohort of patients with differentiated thyroid carcinoma

Authors: Massimo GIUSTI, Giulia MELLE, Monica FENOCCHIO, Lorenzo MORTARA, Francesca CECOLI, Valeria CAORSI, Diego FERONE, Francesco MINUTO, Eida RASORE
doi:10.1631/jzus.B1000382

J. Zhejiang Univ.-Sci. B (Biomed. & Biotechnol.), 2011 Vol. 12 No.3 P.163-173

Abstract: Differentiated thyroid carcinoma (DTC) generally has a favorable outcome. Thyroid disease, treatments, stress, and comorbidity can compromise health-related quality of life (QoL) and indirectly weigh upon the outcome. From 2004 to 2008, we evaluated QoL longitudinally in 128 DTC subjects. During scheduled examinations, subjects were asked to undergo a semi-structured psychiatric interview and five rated inventories. The same examination was conducted in 219 subjects after surgery for benign thyroid pathology. Low scores represent a better QoL. DTC and control subjects were similar in terms of age, male/female ratio, concomitant psychopharmacological treatments, and frequency of psychiatric diseases. In DTC subjects, Billewicz scale (BS) scores showed an increasing trend over time, especially among females. The ad hoc thyroid questionnaire (TQ) scores were similar in both groups and did not change over time, but at the end of the study ad hoc TQ and BS were significantly related. Ad hoc TQ scores were also related to age on entry to the study. In both male and female DTC subjects, Hamilton's tests for anxiety (HAM-A), but not for depression (HAM-D), showed an improving trend. At the end of the study, HAM-A and HAM-D scores were comparable to those of the control group. HAM-A and HAM-D were both positively correlated with the stage of cancer and the time between diagnosis and treatment. Only HAM-D correlated with age on entry to the study. Kellner symptom questionnaire (KSQ) item scores were higher in DTC subjects than in controls. The change over time in the items including anxiety, somatization, depression, and hostility was significant. Somatization and hostility were more significantly reduced in DTC females than in DTC males. Hostility scores were significantly lower in DTC subjects than in controls at the end of the study. Somatization and depression were significantly related to staging on diagnosis and age on entry to the study. Our study confirms a wide variation of illness perception in DTC subjects, which is generally unrelated to the favorable clinical follow-up of the disease. Psychological evaluation during long-term follow-up improved QoL scores, which reached the same levels noted in subjects with a history of thyroid surgery for benign thyroid pathology. Our data indicate that special attention should be paid to QoL in older DTC subjects and those with more severe staging on diagnosis.