

Effects of concomitant diabetes mellitus and hyperthyroidism on testicular and epididymal histoarchitecture and steroidogenesis in male animals*

Nazar Ali KOREJO^{1,2}, Quan-wei WEI¹, Atta Hussain SHAH², Fang-xiong SHI^{†‡1}

⁽¹⁾Laboratory of Animal Reproduction, College of Animal Science and Technology, Nanjing Agricultural University, Nanjing 210095, China)

⁽²⁾Faculty of Animal Husbandry and Veterinary Sciences, Sindh Agriculture University Tandojam, Tandojam 70060, Hyderabad, Pakistan)

[†]E-mail: fxshi@njau.edu.cn

Received Mar. 27, 2016; Revision accepted July 13, 2016; Crosschecked Oct. 18, 2016

Abstract: This study evaluated the effects of comorbid disorders of diabetes and hyperthyroidism in the adult male mice. In total, 32 ICR strain mice were equally distributed into four groups: control (C), diabetic (D), diabetic-plus-hyperthyroid (DH), and hyperthyroid (H). Mice allocated for diabetes received a single intraperitoneal injection of streptozotocin (STZ) at 200 mg/kg body weight. At the onset of diabetes, one group of mice was concomitantly injected levothyroxine (LT4; 0.3 mg/kg body weight) and the other set of animals received the same treatment independently on a daily basis. The body weight, as well as the testicular and epididymal weights, was reduced markedly in D and DH mice. Higher trends of blood glucose levels were seen in the DH group, in comparison to euthyroid diabetic mice. Thyroid hormones could exert a transient effect on blood glucose homeostasis by altering the serum blood glucose level in diabetic patients. Histomorphometric analysis showed increased luminal sizes of seminiferous tubules, along with decreased epithelial height and atrophic changes in germinal stem cells in the testis of DH and H mice. Caput epididymis of DH mice showed extensive compaction of principal cells, loss of stereocilia, lipid vacuolization, and inflammatory infiltrations; however, damaged tubular integrity, packed clear cells, exfoliated cells, and round spermataids were profoundly noticed in the cauda epididymis. Hyperthyroidism elevated the serum testosterone levels in H and DH mice and produced critical damages to the histoarchitecture of the epididymis. Collectively, this experiment endeavored to mimic the polyglandular autoimmune syndrome, which will be helpful to better understand the reasons for male infertility in diabetic-cum-hyperthyroid patients.

Key words: Diabetes, Hyperthyroidism, Testicular and epididymal morphology
<http://dx.doi.org/10.1631/jzus.B1600136>

CLC number: Q451

1 Introduction

Diabetes mellitus (DM) and thyroid dysfunction (TD) are the most common endocrine disease conditions

affecting not only the human population (Kadiyala *et al.*, 2010; Duntas *et al.*, 2011) worldwide, but also many animal species (Taniyama *et al.*, 1993; Hoenig, 2002; Lederer *et al.*, 2009; Singh and Beigh, 2013; Hoenig, 2014). Both metabolic manifestations have an underlying pathology, intersecting with one another through disorders of insulin and thyroid hormones. Modulation of insulin sensitivity and feedback of thyroid hormones are controlled centrally at 5'-adenosine monophosphate-activated protein kinase (AMPK) (Goglia *et al.*, 1999). The concomitant presence of

[‡] Corresponding author

^{*} Project supported by the National Natural Science Foundation of China (Nos. 31572403, 31172206, and 31402075)

  ORCID: Nazar Ali KOREJO, <http://orcid.org/0000-0002-8141-3637>; Fang-xiong SHI, <http://orcid.org/0000-0001-6271-6184>

© Zhejiang University and Springer-Verlag Berlin Heidelberg 2016

TD and DM may be due to an overlap between the autoimmune syndromes exemplified in polyglandular autoimmune syndrome type 2, in which type 1 DM and Hashimoto's disease are among the most frequently observed complications (Betterle *et al.*, 2002). Reduced fertility and poor sperm quality have been observed in patients with type 1 DM (Mulholland *et al.*, 2011). Nuclear and mitochondrial damages have been seen in human sperm samples obtained from diabetic males (Agbaje *et al.*, 2007), suggesting that hyperglycemia may cause oxidative stress and free radical damage to sperm DNA. Correspondingly, thyroid hormones, most notably triiodothyronine (T3), were reported to have a significant influence in the regulation of Sertoli cell proliferation and differentiation during testicular development encompassing the assembly of the blood-testis barrier (van Haaster *et al.*, 1993; de Franca *et al.*, 1995). Moreover, T3 is also reported to bring around Leydig cell differentiation and stimulation of steroidogenesis in the testis of rats (Mendis-Handagama and Siril Ariyaratne, 2005).

The coexistence of and relationship between TD and DM have been addressed by many researchers (Wu, 2000; Betterle and Zanchetta, 2003; Betterle *et al.*, 2004; Barker *et al.*, 2005; Blois *et al.*, 2010; Hage *et al.*, 2011; Shaikh *et al.*, 2014). The effects of these concurrent conditions on different systems of the body have been discussed only as retrospective studies on the basis of some naturally occurring clinical case records in humans, but the data were found lacking in the context of research trials into such a syndrome and its effects on reproductive health. Only few authors have highlighted the role of thyroid hormones in the development of testis and spermatogenesis during adulthood (Zamoner *et al.*, 2007; Sahoo *et al.*, 2008). Considering the situation, this study was planned to mimic such a polyglandular complication by inducing DM concomitantly with hyperthyroidism through injections of streptozotocin (STZ) and levothyroxine (LT4). The effects of these comorbid metabolic manifestations were investigated individually in controlling diabetic and hyperthyroid animals; however, these disorders were simultaneously induced in the same experimental animals to observe their effects on the morphology of testes and epididymides, along with quantitative estimation of some endocrine hormones.

2 Materials and methods

2.1 Ethics statement

The experimental protocols involving mice were conducted in accordance with the Guide for the Care and Use of Laboratory Animals prepared by the Institutional Animal Care and Use Committee of Nanjing Agricultural University, China.

2.2 Animals and treatments

Thirty-two young healthy male mice of ICR strain (Institute of Cancer Research, Philadelphia, USA; species *Mus musculus*) (Hayashi *et al.*, 2006) at 6 weeks of age with average body weight of 30–35 g were purchased from Qinglongshan Laboratory Animal Company (Nanjing, China). The mice were kept in a room with controlled temperature (21–22 °C), lighting (12-h light, 12-h dark), and humidity (65%–70%). All mice were tagged and initial body weights were recorded. Mice were fed with standard balanced mouse pellets, and drinking water was given *ad libitum*.

Our experiment has 5-week duration and started when the mice were 6 weeks of age. The mice were divided into four groups: control (C), diabetic (D), diabetic-plus-hyperthyroid (DH), and hyperthyroid (H), each comprising eight replicates. Nonfasting blood glucose levels of all mice were measured through tail vein puncture by using the Sannuo rapid blood glucose meter (Sinocare Inc., Changsha, China). Body weights, along with feed and water consumption, of all groups were recorded on every alternate day. Mouse litter was changed twice a day to provide dry bedding, particularly for polyuric animals with ketonic smell. Feed index (grams per 10 g) and water index (milliliters per 10 g) were calculated for each group as follows: food consumption index = total food consumed per day/body weight × 10; water intake index = total water intake per day/body weight × 10. Relative testis/body weight ratio (%) was calculated using the following formula: weight of testes/total body weight × 100%.

Mice allocated for induction of DM were kept off feed for 12 h (only water was allowed). STZ was dissolved in cold citrate buffer (pH 4.4) for immediate use within 20 min. Mice of groups D and DH were given a single intraperitoneal injection of STZ at the

dose of 200 mg/kg body weight (Hayashi *et al.*, 2006); they were additionally offered 10% (0.1 g/ml) sucrose in place of water on the first day of injection just to prevent them from hypoglycemic shock, which was replaced by fresh water on the next day. Nonfasting blood glucose was examined through tail vein puncture 3–5 d after STZ injection. Mice with random blood glucose level >17 mmol/L (normal: random 7.1–8.2 mmol/L) were considered diabetic. The mice of the DH and H groups were intraperitoneally injected with LT4 (0.3 mg/kg body weight) (Kung and Ng, 1994; Chandra *et al.*, 2010; Kim *et al.*, 2012) on a daily basis till the end of the experiment. The experimental mice were kept without any type of reversal treatment such as insulin or methimazole, throughout the study period.

2.3 Sample collection

After weighing the animals, blood samples were collected from mice anesthetized with halothane through the orbital artery, and mice were euthanized by decapitation. The paired testes and epididymides were weighed and then the left testis and epididymis were fixed in 4% (0.04 g/ml) paraformaldehyde for histomorphological analysis. The blood samples were centrifuged at 4000g for 10 min to retrieve sera and stored at –80 °C until further use.

2.4 Measurement of serum hormones

The levels of thyroid-stimulating hormone (TSH) and insulin (μ IU/ml), thyroxine (T4), T3, and testosterone (ng/ml) were determined by commercial radio immunoassay (RIA) kits (Shanghai University of Traditional Chinese Medicine, Shanghai, China) at the General Hospital of the Nanjing Military Command, Nanjing, Jiangsu, China.

2.5 Histomorphology under light microscope

The fixed tissues were dehydrated through a graded series of alcohol, cleared in xylene, and embedded in paraffin. Sections (5- μ m thickness) were cut perpendicular to the longest axis of the testis and epididymis, mounted on glass slides, and stained with hematoxylin and eosin (Nanjing Jiancheng Bioengineering Institute, Nanjing, China). Ten seminiferous tubules (STs) of the testis from each replicate were evaluated, under 100 \times , 400 \times , and 1000 \times magnifications, according to the method of Navarro-Casado

et al. (2010). Similarly, epididymal tubules were examined in the proximal caput, and measurements were conducted horizontally from one edge to the next for all visible tubules; however, all apparent tubules were evaluated in the distal cauda region. Three independent observers unaware of the slide identity were asked to observe and report histomorphological changes. Germ cells, epithelial cells, and interstitial spaces were examined, and their diameters, extent of epithelial thickening, and size of lumen of the tubes were recorded in micrometers.

2.6 Statistical analysis

Computations were carried out with SPSS (Version 17.0) and Graph Pad Prism (Version 5.0). All values were expressed as mean \pm standard error of the mean (SEM). The differences across groups were calculated with one-way analysis of variance (ANOVA), followed by Tukey's post hoc test and two-way ANOVA by considering Bonferroni post-tests to compare the means of the replicates, where *P*-values of <0.05 were considered significant.

3 Results

3.1 Weights of body, testes and epididymides, and testis/body weight ratio

The body weight was recorded on alternate days, and their mean values are presented on a weekly basis (Fig. 1a). Generally, the body weights of diabetic mice in the groups D and DH were significantly lower as compared to those of the controls. However, the mice in group H showed reduced body weight following three weeks of the treatment, compared with group C, but the body weight was remain increased in comparison to groups D and DH during the whole study period. Testicular weight was significantly reduced in groups D and DH (26%), while reduction in testicular weight in group H (7%) was not statistically significant compared with control (Table 1). The data on testis/body weight ratio revealed markedly decreased testicular weight in DH mice in comparison to all other groups, with the exception of group H (Fig. 1b). The weights of the epididymides were significantly reduced in groups D (38%) and DH (26%), while in group H (13%), the decrease was not significant (Table 1).

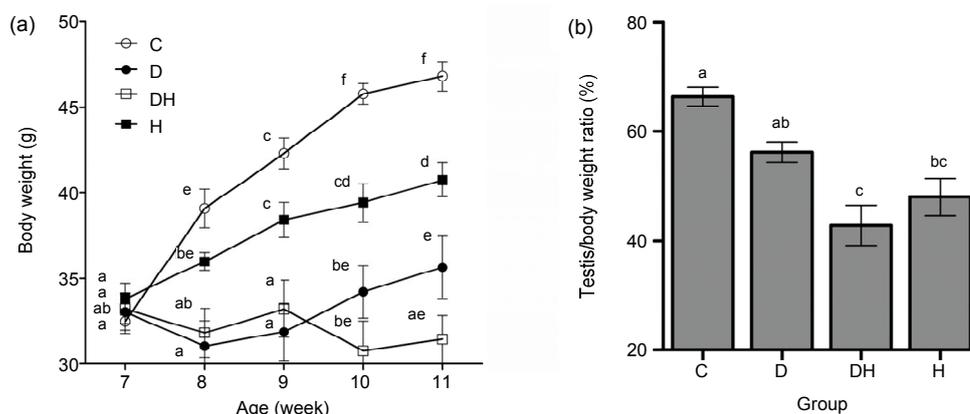

Fig. 1 Effects of STZ-induced diabetes and hyperthyroidism on average weekly body weight (a) and testis/body weight ratio (b) in adult mice

(a) Body weights were significantly decreased in all diabetic groups (diabetic (D) and diabetic-plus-hyperthyroid (DH)) from 7 to 11 weeks of age compared with control (C) and hyperthyroid (H); (b) The least testis/body weight ratio was noticed in the DH group. The values are expressed as the mean \pm SEM ($n=8$), and different labels indicate significant ($P<0.05$) differences among groups. The label “ab” at 7 weeks of age represents the D group

Table 1 Testicular and epididymal weights and diameters of tubules along with the sizes of their lumens

Group	Testes weight (g)	Epididymis weight (g)	Seminiferous tubule, epithelial cell height (μm)	Seminiferous tubule, lumen diameter (μm)	Epididymis, caput diameter (μm)	Epididymis, caput lumen diameter (μm)	Epididymis, cauda diameter (μm)	Epididymis, cauda lumen diameter (μm)
C	0.27 \pm 0.01 ^a	0.08 \pm 0.01 ^a	60.5 \pm 1.38 ^a	74.25 \pm 2.15 ^a	152.6 \pm 3.27 ^a	63.8 \pm 2.84 ^a	318.7 \pm 5.53 ^a	280.2 \pm 5.63 ^a
D	0.20 \pm 0.01 ^b	0.05 \pm 0.01 ^b	50.4 \pm 1.46 ^b	114.20 \pm 2.91 ^b	120.2 \pm 2.00 ^b	72.2 \pm 2.36 ^a	272.7 \pm 9.48 ^b	228.5 \pm 6.01 ^b
DH	0.20 \pm 0.01 ^b	0.06 \pm 0.00 ^b	56.7 \pm 1.50 ^b	91.80 \pm 2.59 ^c	103.9 \pm 1.98 ^c	66.7 \pm 3.43 ^a	193.7 \pm 9.77 ^c	121.2 \pm 12.92 ^c
H	0.25 \pm 0.00 ^a	0.07 \pm 0.00 ^a	55.0 \pm 1.71 ^b	98.80 \pm 3.20 ^c	139.0 \pm 5.73 ^d	84.2 \pm 2.39 ^b	291.3 \pm 8.39 ^{ab}	251.9 \pm 9.32 ^{ab}

Values are expressed as mean \pm SEM ($n=8$). In each column, different labels indicate significant differences among groups for each parameter at $P<0.05$

3.2 Blood glucose levels

Nonfasting blood glucose levels were noted down prior to induction of diabetes and thereafter throughout the study period. The results crossing the maximal limit (27.8 mmol/L) of the screening device were displayed as HI (high). Such high values were mostly seen in the replicates of samples from the DH group and are presented as 28 mmol/L. Blood glucose level was significantly increased in all the diabetic groups (D and DH) in comparison to groups C and H (Fig. 2). This increase was noticed 3–5 d after STZ injection and then remained high throughout the study period. However, about 3 weeks after injection, increased blood glucose levels were observed in the DH group as compared to the euthyroid D group, which further concurred with each other.

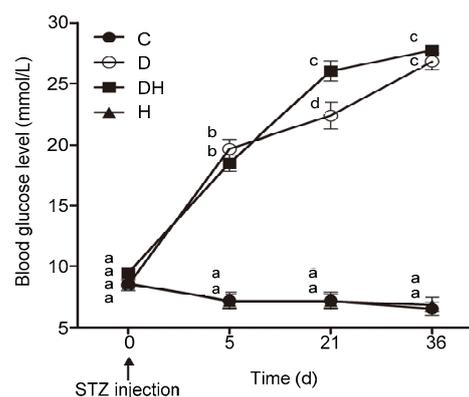

Fig. 2 Average random blood glucose level of each group recorded at different days

Blood glucose levels of all diabetic mice were increased compared to the C and H groups. Data are shown from the time point of STZ injection and thereafter at various days during the observational period. Each value represents the mean \pm SEM ($n=8$). Different labels indicate significant ($P<0.05$) differences among groups

3.3 Food and water consumption

Fig. 3a represents the average food consumption index, which was significantly increased in the D (83%), DH (133%), and H (101%) groups of mice compared with that in the C group, while no major difference was established among the mice in the D and H groups. However, the feed consumption ratio of mice in the DH group was significantly higher (27%) than that in the D group of mice. The average water utilization index was found to be elevated in the mice of the DH group (274%), followed by those in the D (197%) and H (96%) groups, compared with the mice in the C group (Fig. 3b). Our experimental findings indicate that hyperthyroidism augments food and water consumption when it is induced concomitantly with diabetes.

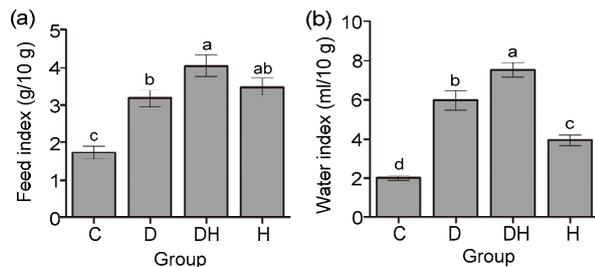

Fig. 3 Food and water consumption indexes of experimental mice under different treatments

(a) Average food consumption index=total food consumed per day/body weight \times 10; (b) Average water consumption index=total water consumed per day/body weight \times 10. Data are shown as mean \pm SEM ($n=8$) and different labels indicate significant ($P<0.05$) differences among groups

3.4 Serum hormonal profile

Fig. 4a depicts that nonfasting serum insulin level was considerably decreased in DH mice, compared with the C and H groups; however, it was significantly decreased in the D group than in the C group. Hyperthyroidism significantly augmented the serum testosterone levels (Fig. 4b) in the H and DH groups in comparison to the C and D groups; however, serum testosterone levels were found to be reduced in diabetic mice compared with all other experimental animals. The total serum TSH level showed no statistical difference among the D, DH, and C groups; however, it was significantly reduced in the H group as compared to all other groups, with the exception of DH (Fig. 4c). Fig. 4d illustrates that T4 levels were significantly reduced in the D group as compared to

all other experimental animals; however, markedly raised values were noticed in the DH and H groups. T3 levels were surprisingly low in DH mice compared with that in H and C mice, while no apparent change was seen between the D and DH groups (Fig. 4e).

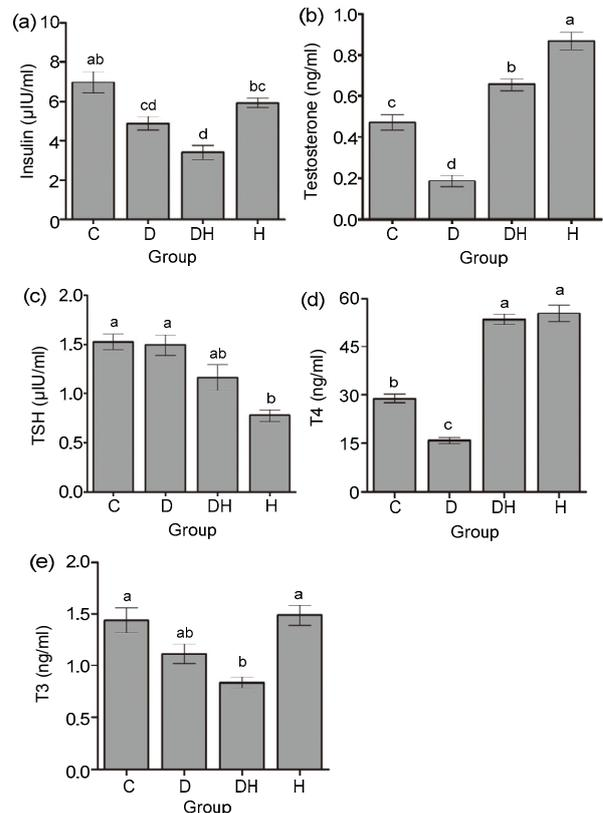

Fig. 4 Quantitative measurements of serum levels of insulin (a), testosterone (b), TSH (c), T4 (d), and T3 (e) in different groups of mice

Each value represents the mean \pm SEM ($n=8$) and different labels indicate significant ($P<0.05$) differences among groups

3.5 Histological evaluation of testicular and epididymal sections

Histological observation of the testicular sections of mice showed considerably diminished epithelial height of STs in the D (17%), DH (6%), and H (9%) groups, compared with the control. The sizes of lumina of these tubes were found to be critically increased, with a low cell density in the testes of D mice (54%), followed by H (33%) and DH (24%) mice, while variation among DH and H mice was not significant (Table 1 and Figs. 5 and 6). Panels D, D1, D2, and DH of Fig. 5 depict amorphous material and edema in the interstitial connective tissues in all diabetic groups. Furthermore, distortions of the seminiferous

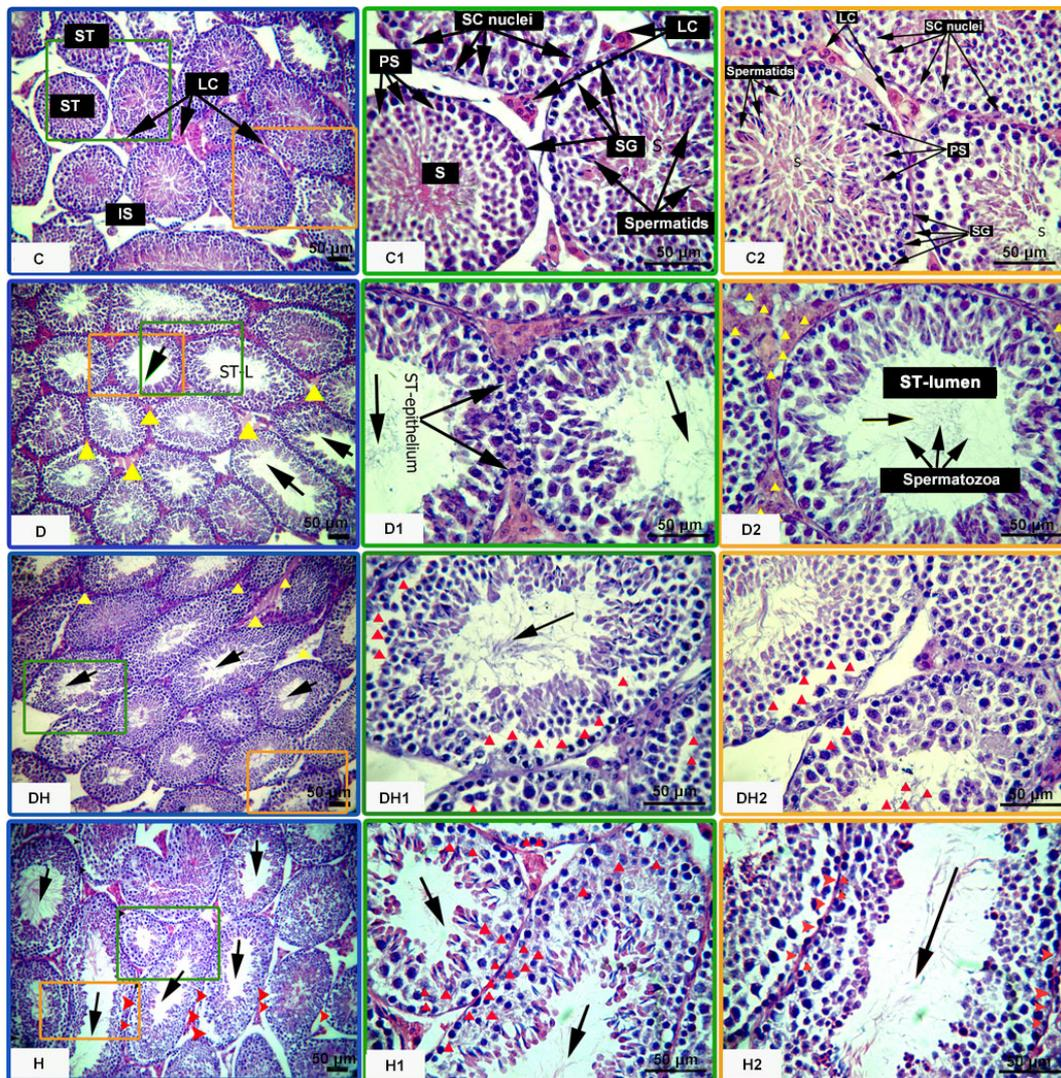

Fig. 5 Effects of diabetes and hyperthyroidism on the histoarchitecture of seminiferous tubules in adult mice

Following fixation, the paraffin-embedded testes were cut perpendicular to the longest axis of the testes at 5- μ m thickness, mounted on glass slides, and stained with hematoxylin and eosin. Ten consecutive seminiferous tubules from each replicate were evaluated, following a line from the edge to the center of the cross section of the testis according to a systematic method of microscopic analysis. The images pasted with letter C represent control mice, showing the following normal features: ST, seminiferous tubule; LC, Leydig cells; SC, Sertoli cells; IS, interstitial space; SG, spermatogonia; PS, primary spermatocytes; S, spermatocytes. The yellow triangular arrow heads show the accumulation of edematous fluid in D, D2, and DH. Missing germinal cells and apoptosis have been marked by red triangular arrow heads in DH1, DH2, H, H1, and H2. The black arrows indicate the increased sizes of lumina of seminiferous tubules. Representative images were captured at 100 \times and 400 \times magnifications. Different markings inside the images were inserted through Adobe Photoshop CS5, and bars are 50 μ m in size (Note: for interpretation of the references to color in this figure legend, the reader is referred to the web version of this article)

epithelia, along with abnormal cellular attachment in the lineage of germ cells, were also noticed at many sites in the tubules of treated animals (panels D and D1 of Fig. 5). Panels DH1, DH2, H, H1, and H2 of Fig. 5 and panels C1, C2, C5, and D3 of Fig. 6 illustrate the missing or atrophic germinal stem cells and spermatocytes in the DH and H groups, during the

cell cycle stages I–VI and X of STs. Masses of residual bodies at stages XI–XII were only seen in the DH group (panel C6 of Fig. 6). In comparison to treated animals, the testicular cells of control mice were well organized, STs were intact, and germinal cells maintained their associations (panels C, C1, and C2 of Fig. 5).

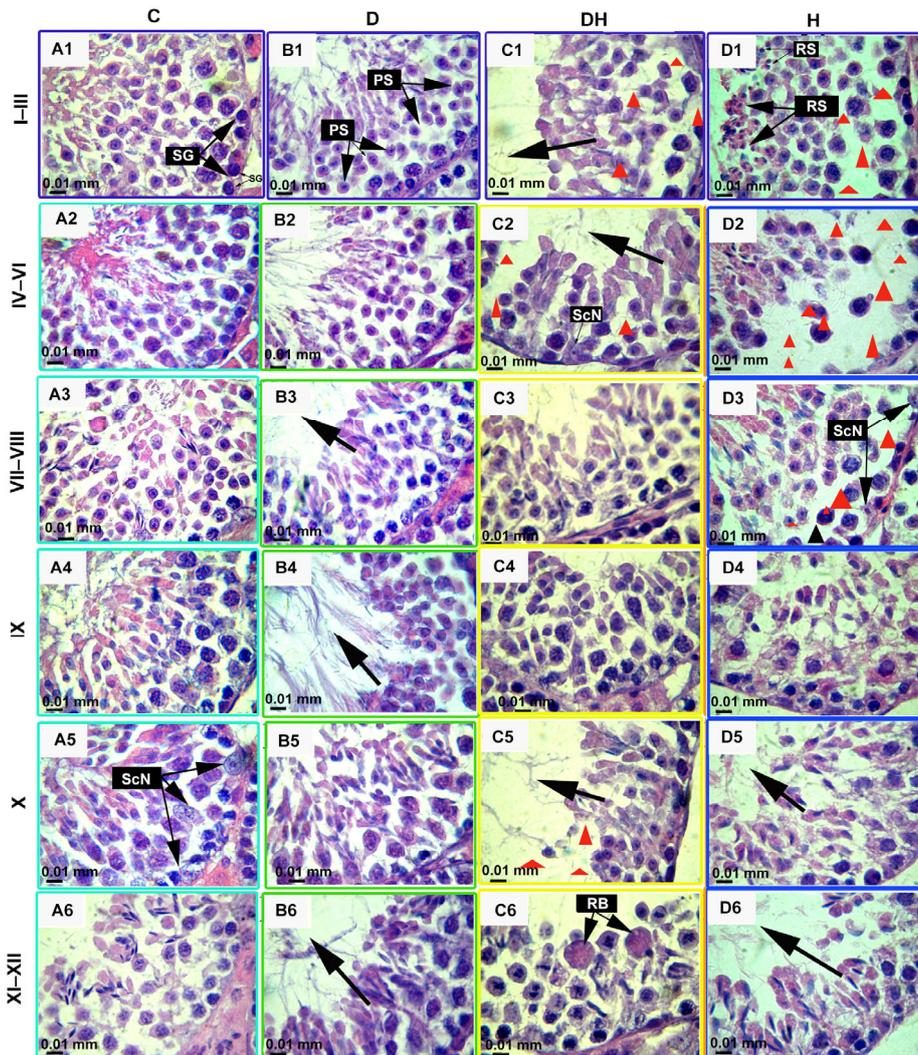

Fig. 6 Hematoxylin and eosin stained images of testes of STZ- and T4-treated mice at the age of 11 weeks

These micrographs represent the most frequently observed structural changes inside the seminiferous tubules, evaluated by a systematic method of light microscopic examination under 1000 \times magnification with oil immersion. The images in each column represent the different experimental groups, viz., control (C), diabetic (D), diabetic-plus-hyperthyroid (DH), and hyperthyroid (H). These photomicrographs show the histopathological changes at different stages of the seminiferous tubule at diverse stages in the cycle of spermatogenesis. These stages are marked at the left side of the figure and are denoted according to the staging method defined for laboratory mouse (Russell, 1990). Different abbreviated markings and arrows indicate the following: SG, spermatogonia; PS, primary spermatocytes; RS, round spermatids; ScN, Sertoli cell nuclei; RB, residual bodies. The missing or reduced-size germinal stem cells and spermatocytes are very prominent in C1, C2, C5, D1, D2, and D3 (marked with red triangles) and increased luminal sizes of tubules are marked by black arrows. Different markings inside the images were inserted through Adobe Photoshop CS5, and bars are 10 μ m in size (Note: for interpretation of the references to color in this figure legend, the reader is referred to the web version of this article)

The morphometric assessment of epididymal sections showed highly differentiated epithelium surrounded by stroma in the caput, corpus (results not shown), and cauda of control mice. The spermatozoa were seen in the lumen enclosed by pseudostratified epithelium, composed of five distinct cell types, i.e., principal, basal, halo, apical, and clear cells. The tall

columnar cells consist of basally located nuclei and are the principal cells. The stereocilia or microvilli were prominent as minute cytoplasmic projections at the plasma membrane of the caput. The plasma membrane of cauda epididymis (CdE) was found confined to a good number of clear cells. In STZ-diabetic-plus-hyperthyroid-treated mice, the mean

diameter of the proximal caput epididymis (CpE) was considerably low (32%), followed by the same in the D (21%) and H (9%) groups, compared with the C group. However, the lumen diameter of CpE is significantly increased in the H group (32%) only, compared to all other groups (Table 1). Correspondingly, the diameter of distal CdE was found to be low in the DH group (39%), followed by the D group (14%), compared to the C group, while the diameter of this segment was elevated in the H group (50%) compared with DH; however, no statistical difference was noticed among the C, D, and H groups of mice. Similarly, the lumen diameter of CdE was found to be critically diminished in the DH group (62%), followed by the D group (18%), compared to the C

group; nevertheless, the diameter was still considerably wide in the H group (107%) relative to that of DH mice (Table 1). In the D and DH groups of mice, no spermatozoa were seen at the proximal CpE (Fig. 7, B1, B2, C1, and C2); however, few germ cells could be seen in the H animals (Fig. 7, D1 and D2) compared with controls. In contrast, distal cauda segments of the epididymis showed spermatozoa in the lumen of tubes (Fig. 7, C3, C4, D3, and D4). Comparatively, the epididymis of the DH mice was found to be critically damaged, where the stereocilia of the caput were found partially lost, broken, and irregular in their structure (Fig. 7, C2). The tubular shrinkage in the caput and caudal segments of all treated animals caused compaction of the principal and clear cells to

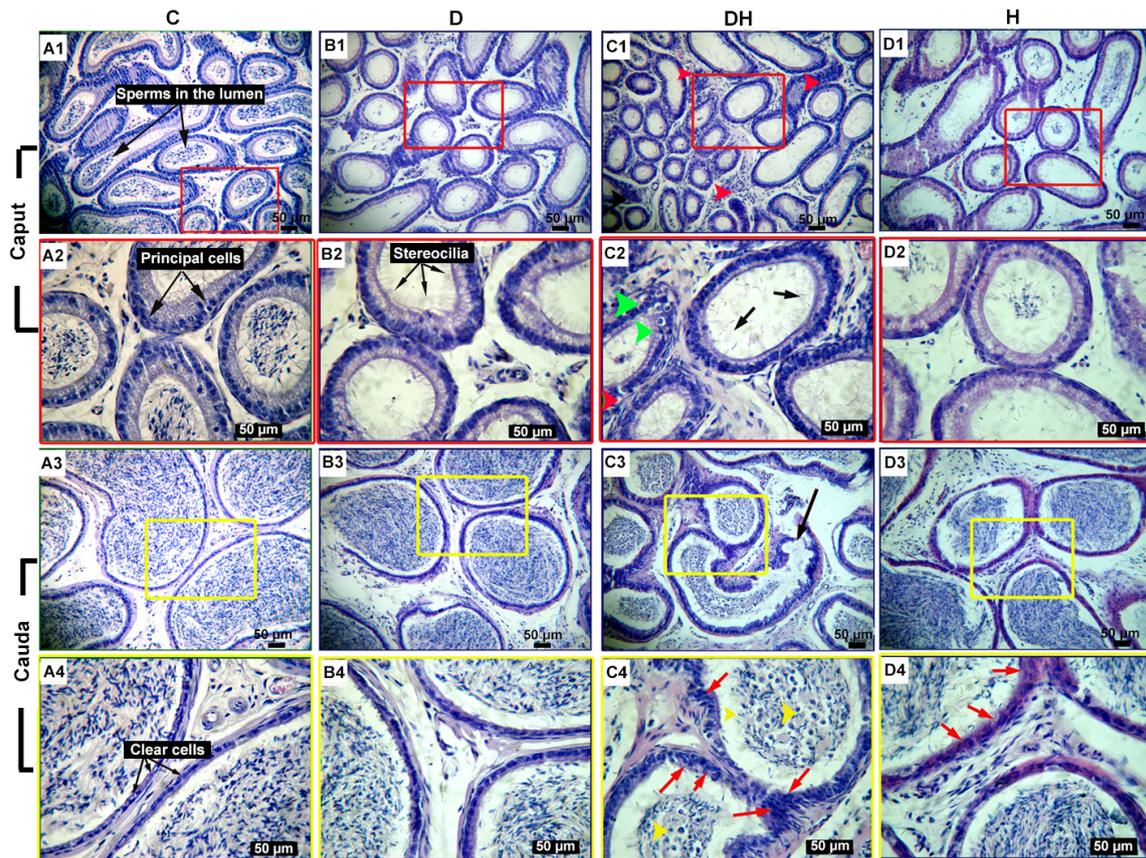

Fig. 7 Hematoxylin and eosin stained proximal caput and distal cauda of epididymis of adult mice under different treatments

Each column shows different treatment groups, viz., control (C), diabetic (D), diabetic-plus-hyperthyroid (DH), and hyperthyroid (H). Normal findings in control were captured at magnifications of 100 \times and 400 \times in A1, A3 and A2, A4, respectively. Comparatively, the epididymis of the DH mice was found to be critically damaged, with the caput depicting lack of germ cells in the lumen, broken and weak stereocilia (black arrows), and lipid vacuolization (green arrow heads) in the principal cells in panels C1 and C2 and inflammatory infiltrations (red arrow heads) were noticed in C1. The round bodies and exfoliated germ cells (yellow arrow heads) in C3 and C4, cribriform changes and compaction of clear cells (red arrows) are marked in the cauda epididymis in C4 and D4. Bars are 50 μ m in size (Note: for interpretation of the references to color in this figure legend, the reader is referred to the web version of this article)

variable degrees in the epithelia, leading to heterochromatic cellular lineage and thickened basement membrane. Panels C1 and C2 of Fig. 7 represent lipid vacuolizations and inflammatory infiltrations in the CpE of DH mice, while the CdE of the same group revealed exfoliated cells and round spermatids (Fig. 7, C3 and C4). The cribriform changes were more evident in the DH and H groups in the distal cauda segments (Fig. 7, C4 and D4).

4 Discussion

This is the first time that the concomitant effects of diabetes and hyperthyroidism, as well as their subsequent metabolic effects in terms of abnormalities in reproduction and fertility of mice, have been investigated.

STZ-induced diabetes and hyperthyroidism produce adverse effects on growth and body metabolism of the animals by decreasing their absolute weights. This confirms the anabolic role of insulin and T4 as catabolic hormones. Similarly, lower body weights have been reported in nude mice following STZ injection (Graham *et al.*, 2011). The hyperthyroid mice consumed more but gained less, which is because of hyperthyroidism; hyperthyroidism has been shown to cause reduction of weights mainly due to the catabolic effects on adipose and muscle tissues (Iwen *et al.*, 2013). In our study, the body weights of the mice within treated groups at different time points were nonsignificantly decreased from the start of treatment until 2–3 weeks of study. These results suggest that STZ and LT4 may not have a direct effect on the body weight of animals.

Decreased relative testicular weights were observed in hyperthyroid and STZ-diabetic-plus-hyperthyroid mice in our study. Similarly, larger thyroid hormone doses were reported to result in decreased weights of testes and seminal vesicles (Krassas *et al.*, 2010). Our results showed decreased testicular weights (26%) in all diabetic mice. Similarly, in adult IRS2 (Insulin Receptor Substrate 2) deficient mice (8–12 weeks of age), reduced testicular weight (45%) was reported (Griffeth *et al.*, 2013). Furthermore, reduced testicular weights were also observed in Akita homozygous mice at the age of 9 weeks (Schoeller *et al.*, 2012).

The STZ-induced diabetes, individually and concomitantly with hyperthyroidism, produced inhibitory effects on the absolute weight of the epididymis. Consistent atrophic changes in the epididymis were found in STZ-diabetic animals by other investigators (Soudamani *et al.*, 2005; Navarro-Casado *et al.*, 2010).

Following STZ injection, the nonfasting blood glucose level significantly increased in all diabetic (D and DH) animals. Similar findings were reported earlier (Kianifard *et al.*, 2012). Moreover, DH mice showed higher levels of glucose at 3 weeks of treatment in comparison to euthyroid diabetic animals. However, the control and the hyperthyroid mice did not develop any statistically significant difference during the study period. The increment of blood glucose at a time point in DH mice might be due to thyrotoxicosis, which previously has been reported to cause increased gluconeogenesis and reduced glycogen synthesis in subclinical and overt hyperthyroid animals (Maratou *et al.*, 2010). These findings suggest that in the long run, there is no significant effect of hyperthyroidism on random blood glucose level. However, thyroid hormones can produce transient effects on blood glucose homeostasis by altering the serum blood glucose levels in diabetic patients. Furthermore, the blood glucose levels were found to constantly increase in D and DH mice from the point of injection till the end of the study period. This suggests that STZ may not have a direct effect on the blood glucose level of the animals.

This work revealed higher food and water consumption in diabetic mice as compared to the mice in the control group, which is in agreement with previously reported studies (Hayashi *et al.*, 2006; Akbarzadeh *et al.*, 2007). However, hyperthyroidism resulted in increased food and water consumption when induced concomitantly with diabetes only. These findings are consistent with previous reports (Messarah *et al.*, 2011).

Hyperthyroidism, when induced concomitantly with STZ-induced diabetes, can change the levels of various hormones (insulin, testosterone, TSH, T4, and T3). We found that nonfasting serum insulin concentration was markedly reduced in euthyroid D and DH mice. The ddY strain mice showed slightly decreased insulin levels over time, following induction of STZ-DM (Hayashi *et al.*, 2006). We found virtually

normal insulin levels in hyperthyroid mice, which were in line with the results of previous researchers (Roubsanthisuk *et al.*, 2006). Our data are in agreement with previous findings (O'Meara *et al.*, 1993) suggesting that the disturbed serum insulin levels in H mice could be due to different degrees of insulin resistance and the half-life of that hormone inside the body.

In this study, the serum testosterone levels were severely decreased in diabetic mice. Similarly, reduced levels of testosterone and luteinizing hormone (LH), along with normal follicle-stimulating hormone (FSH), have been reported earlier in Akita homozygous mice (mutant at *ins2* gene) in comparison to wild-type animals (Schoeller *et al.*, 2012). Insulin is known to affect the hypothalamic-pituitary axis, which can alter serum levels of hormones important in spermatogenesis (Bucholtz *et al.*, 2000). Decreased levels of FSH and LH, with nonsignificantly decreased testosterone, have been reported in STZ-diabetic adult rats (Kianifard *et al.*, 2012). Per se, it could be assumed that the lack of insulin in diabetic mice might have reduced the production of pituitary hormones, particularly gonadotropins, and caused the resultant reduced fertility in animals. Our data showed that hyperthyroidism significantly enhanced the testosterone level in diabetic mice (DH) compared with euthyroid D and C mice, and this increment was more profound in the mice of the H group. The steroidogenic enzymes responsible for androgen biosynthesis are regulated directly or indirectly through thyroid hormones (Cortés *et al.*, 2014). The numbers of LH receptors and the steroidogenic regulatory proteins and enzymes are directly affected by T3 hormone. Steroidogenic factor-1 acts as a mediator for T3-induced Leydig cell steroidogenesis (Manna *et al.*, 2001; Maran, 2003). T3 has been proven to induce Leydig cell differentiation and to stimulate steroidogenesis in the rat testis (Mendis-Handagama and Siril Ariyaratne, 2005). Increased testosterone level has been shown by *in vitro* incubation of hyperthyroid rats' Leydig cells (Schneider *et al.*, 1979). Decreased FSH level, either via direct pituitary inhibition or via hastened metabolism, has been reported in hyperthyroid rats, which indicates that the thyroid hormone may stimulate intratesticular 17 β -hydroxysteroid dehydrogenase (Schneider *et al.*, 1979). Thyroid hormones can directly affect the sensitivity

of gonadotrophs toward gonadotropin-releasing hormone (GnRH) and consequently interfere in their production pathways (Krassas *et al.*, 2010).

Unmanaged prediabetes, both type 1 and type 2, may induce a "low T3 state", characterized by reduced serum T3 levels, but nearly normal T4 and TSH levels (Donckier, 2003). Our study revealed that total serum TSH levels were virtually normal in both diabetic and control groups, while it was markedly reduced in the H group of mice. These findings are in agreement with previous reports (Kim *et al.*, 2012). Conversely, reduced levels of T3 and T4 have also been reported in outdoor human patients (Mouradian and Abourizk, 1983; Radetti *et al.*, 1994). Likewise, we noticed reduced levels of serum total T4 in euthyroid diabetic mice. However, our results verified that when hyperthyroidism was induced concurrently with diabetes, it dominantly raised the values of T4 compared to the levels in euthyroid diabetic animals. Similarly, higher values were also noticed in H mice. Our previous work has shown augmented values of total T3, T4, and estradiol (E2) levels in hyperthyroid female rats at postnatal days 10 and 21 (Fedail *et al.*, 2014). LT4 has been found to enhance serum T3 and T4 levels in adult male rats (Kim *et al.*, 2012).

We have found great discrepancy in published data, regarding normal total T4 levels of mouse and rat. In books, it ranges from 10–80 ng/ml (Foster *et al.*, 1983) to (4700 \pm 300) ng/ml (Delahunty and Beamer, 2007). However, the published data of research articles after 2010 show the total T4 level in control subjects as ranging from (13.0 \pm 3.92) ng/ml (Sahoo and Roy, 2012) to (39280.0 \pm 11970) ng/ml (Kim *et al.*, 2012). Such enormous differences in data might be due to the use of different blood samples such as serum or plasma and diverse analytical kits such as RIA and enzyme-linked immunosorbent assay (ELISA).

T3 values were considerably diminished in DH mice, while no apparent variation has been established among other experimental groups. DM influences the assessment of thyrotoxicosis by falsely decreasing the blood levels of T4 and T3 during severely uncontrolled hyperglycemia (Mouradian and Abourizk, 1983). However, significantly reduced T3 level has also been reported 12 h after desistance of insulin treatment in a diabetic patient (Chopra, 1976).

We have reported the novel concomitant STZ-diabetes-and-hyperthyroidism-induced histomorphological changes in the testicular and epididymal tissues in mice. In our experiment, the control group revealed well-organized testicular cell association inside the STs, with intact and regular epithelia. However, pathological changes such as increased luminal sizes of STs, with low cellular densities of variable degrees, were seen amid different groups. The stroma surrounding the STs of diabetic mice showed edematous fluid and amorphous material. In our study, reduced epithelial height and germ cell populations with abnormal cellular lineage were recorded in the STs of diabetic groups. Moreover, missing spermatogonia, primary spermatocytes, and secondary spermatocytes were also observed in the STs of DH animals. Similar changes in the histoarchitecture of testes and disruption of spermatogenesis in adult rats following single intraperitoneal injection of STZ have also been reported by previous researchers (Zhao *et al.*, 2003; Kianifard *et al.*, 2012). Furthermore, supportive evidences for the cellular abnormalities and irregular epithelial lining of STs under thyroid malfunction are available only in neonatal or prepubertal rodents (Lagu *et al.*, 2011; Oatley *et al.*, 2011).

The epididymis, being an important part for the maturation and motility of spermatozoa, remains under the influence of the direct and indirect pathological conditions of testes. Our study has revealed profound adverse effects of STZ-diabetes-plus-hyperthyroidism on the epididymis. Atrophic changes leading to contraction of epididymal sections, along with inflamed epithelial masses, were observed. STZ-diabetes and hyperthyroidism decreased the mean tubular diameters of CpE and CdE. The hyperthyroidism-plus-STZ-diabetes group showed segment-specific effect, as the reduction in diameter and luminal space was more pronounced in the CdE as compared to the caput region. No spermatozoa in the proximal CpE of D or DH groups were seen; however, few germ cells were present in the H group of mice. Similar histological changes under the influence of short-term STZ-induced diabetes have been reported in prepubertal Wistar rats (Soudamani *et al.*, 2005; de Grava Kempinas and Klinefelter, 2014). T4 treatment in prepubertal and adult rats showed fluctuations in the concentrations of different lipid classes in epididymal-specific regions, which indicated fertility disturbances in male animals

during hyperthyroidism (Pereira *et al.*, 1984). Positive correlations between vascular endothelial growth factor receptor 2 (VEGFR2), VEGF-A and triglyceride levels have been reported to cause lipid abnormalities in diabetes (Ruszkowska-Ciastek *et al.*, 2014). In our study, thyrotoxicosis along with STZ-induced diabetes pronouncedly affected the histoarchitecture of the epididymal tube, in terms of reduced germ cell population, loss of stereocilia, clumping of epithelial cells, and lipid vacuolization along with inflammatory infiltrations, exfoliated cells, and round spermataids with cribriform changes. All these findings were also revealed to a lesser degree in diabetic and hyperthyroid animals, which, plausibly, indicated male infertility. Our results are in agreement with the result of previous researchers (Kühn-Velten *et al.*, 1984; Singh *et al.*, 2009; Navarro-Casado *et al.*, 2010), who studied STZ-induced diabetes and thyroid alterations individually, in terms of reduced epididymal weight and lumen diameter at different segments with variable degrees and the ages of the animals. Some of them showed that epididymal changes are produced through the indirect deficiency of androgen hormone. Our study showed minor effects on the histology of epididymal segments in STZ-diabetic and hyperthyroid control groups. However, we demonstrated that diabetes together with hyperthyroidism can significantly affect the level of testosterone and lead to severe damages in the histomorphometric organization of the epididymis of adult animals. Similarly, increased testosterone level has long been shown following T4 administration (Schneider *et al.*, 1979). Furthermore, defective sexual development has been noticed due to alteration in LH pulse frequency, in the presence of high level of testosterone (Chandrasekhar *et al.*, 1985). These results suggest that altered testosterone level in the blood can produce detrimental changes in the microenvironment of the epididymis.

5 Conclusions

Herein, we conclude that ICR mice can better serve as a model for polyglandular syndrome, particularly when STZ-induced diabetes is to be induced concomitantly with hyperthyroidism. The results of this study provided the evidence that such syndromes produce distinct influence on the food and water consumption, blood glucose level, and weights of

testes and epididymides in adult mice. Likewise, we determined that thyrotoxicosis, independently and concomitantly with diabetes, affects the levels of insulin, testosterone, TSH, T4, and T3 hormones. The histomorphometric analysis in this experiment showed deleterious effects on testicular and epididymal tissues, particularly during concurrent presence of diabetes and hyperthyroidism. This study revealed increased luminal size with low cellular density in the STs of different groups. The stroma surrounding the STs of diabetic mice showed edematous fluid and amorphous material. In the epididymis, germ cell depletion, shrinkage of tubules, packed principal and clear cells, lipid vacuolization, abnormal cellular attachment, damaged epithelia with inflammatory and cribriform changes, exfoliated epithelial cells, and round spermatids were prominent in DH mice. We demonstrated that diabetes together with hyperthyroidism can significantly elevate testosterone level and lead to severe effects in terms of the histomorphometry of the epididymis in adult animals. Collectively, this experiment endeavored to mimic the polyglandular autoimmune syndrome, which will be helpful in better understanding the reasons for male infertility in diabetic-cum-hyperthyroid patients.

Acknowledgements

Dr. Zaheer Ahmed NIZAMANI of Department of Veterinary Pathology of Sindh Agriculture University Tandojam, Pakistan, is acknowledged for reading the original manuscript and offering valuable suggestions.

Compliance with ethics guidelines

Nazar Ali KOREJO, Quan-wei WEI, Atta Hussain SHAH, and Fang-xiong SHI declare that they have no conflict of interest.

All institutional and national guidelines for the care and use of laboratory animals were followed.

References

- Agbaje, I.M., Rogers, D.A., McVicar, C.M., *et al.*, 2007. Insulin dependant diabetes mellitus: implications for male reproductive function. *Hum. Reprod.*, **22**(7):1871-1877. <http://dx.doi.org/10.1093/humrep/dem077>
- Akbarzadeh, A., Norouzi, D., Mehrabi, M.R., *et al.*, 2007. Induction of diabetes by streptozotocin in rats. *Indian J. Clin. Biochem.*, **22**(2):60-64. <http://dx.doi.org/10.1007/BF02913315>
- Barker, J.M., Yu, J., Yu, L., *et al.*, 2005. Autoantibody "subspecificity" in type 1 diabetes. *Diabetes Care*, **28**(4): 850-855. <http://dx.doi.org/10.2337/diacare.28.4.850>
- Betterle, C., Zanchetta, R., 2003. Update on autoimmune polyendocrine syndromes (APS). *Acta Biomed.*, **74**(1):9-33.
- Betterle, C., Dal Pra, C., Mantero, F., *et al.*, 2002. Autoimmune adrenal insufficiency and autoimmune polyendocrine syndromes: autoantibodies, autoantigens, and their applicability in diagnosis and disease prediction. *Endocr. Rev.*, **23**(3):327-364. <http://dx.doi.org/10.1210/edrv.23.3.0466>
- Betterle, C., Lazzarotto, F., Presotto, F., 2004. Autoimmune polyglandular syndrome type 2: the tip of an iceberg? *Clin. Exp. Immunol.*, **137**(2):225-233. <http://dx.doi.org/10.1111/j.1365-2249.2004.02561.x>
- Blois, S.L., Dickie, E.L., Kruth, S.A., *et al.*, 2010. Multiple endocrine diseases in cats: 15 cases (1997–2008). *J. Feline Med. Surg.*, **12**(8):637-642. <http://dx.doi.org/10.1016/j.jfms.2010.03.017>
- Bucholtz, D.C., Chiesa, A., Pappano, W.N., *et al.*, 2000. Regulation of pulsatile luteinizing hormone secretion by insulin in the diabetic male lamb. *Biol. Reprod.*, **62**(5): 1248-1255. <http://dx.doi.org/10.1095/biolreprod62.5.1248>
- Chandra, A.K., Sinha, S., Choudhury, S.R., 2010. Thyroxine induced stress and its possible prevention by catechin. *Indian J. Exp. Biol.*, **48**(6):559-565.
- Chandrasekhar, Y., D'Occhio, M.J., Holland, M.K., *et al.*, 1985. Activity of the hypothalamo-pituitary axis and testicular development in prepubertal ram lambs with induced hypothyroidism or hyperthyroidism. *Endocrinology*, **117**(4): 1645-1651. <http://dx.doi.org/10.1210/endo-117-4-1645>
- Chopra, I.J., 1976. An assessment of daily production and significance of thyroidal secretion of 3,3',5'-triiodothyronine (reverse T3) in man. *J. Clin. Invest.*, **58**(1):32-40. <http://dx.doi.org/10.1172/JCI108456>
- Cortés, D.C.C., Langlois, V.S., Fernandino, J.I., 2014. Crossover of the hypothalamic pituitary-adrenal/interrenal, -thyroid, and -gonadal axes in testicular development. *Front. Endocrinol.*, **5**:139. <http://dx.doi.org/10.3389/fendo.2014.00139>
- de Franca, L.R., Hess, R.A., Cooke, P.S., *et al.*, 1995. Neonatal hypothyroidism causes delayed Sertoli cell maturation in rats treated with propylthiouracil: evidence that the Sertoli cell controls testis growth. *Anat. Rec.*, **242**(1):57-69. <http://dx.doi.org/10.1002/ar.1092420108>
- de Grava Kempinas, W., Klinefelter, G.R., 2014. Interpreting histopathology in the epididymis. *Spermatogenesis*, **4**(2): e979114. <http://dx.doi.org/10.4161/21565562.2014.979114>
- Delahunty, K.M., Beamer, W.G., 2007. Endocrinology: bone as a target tissue for hormonal regulation. In: Fox, J.G., Davison, M.T., Quimby, F.W., *et al.* (Eds.), *The Mouse in Biomedical Research*, 2nd Ed. Volume III: Normative Biology, Husbandry, and Models. Academic Press, Burlington, p.123-132. <http://dx.doi.org/10.1016/B978-012369454-6/50058-3>
- Donckier, J., 2003. Endocrine diseases and diabetes. In: Pickup, J.C., Williams, G. (Eds.), *Text Book of Diabetes Mellitus*. Blackwell Publishing Company, Chichester, UK, Vol. 27, p.21-25.
- Duntas, L.H., Orgiazzi, J., Brabant, G., 2011. The interface between thyroid and diabetes mellitus. *Clin. Endocrinol.*, **75**(1):1-9.

- <http://dx.doi.org/10.1111/j.1365-2265.2011.04029.x>
- Fedail, J.S., Zheng, K., Wei, Q., et al., 2014. Roles of thyroid hormones in follicular development in the ovary of neonatal and immature rats. *Endocrine*, **46**(3):594-604. <http://dx.doi.org/10.1007/s12020-013-0092-y>
- Foster, H.L., Small, J.D., Fox, J.G., 1983. *The Mouse in Biomedical Research: Normative Biology, Immunology, and Husbandry*. Academic Press. <http://dx.doi.org/10.1016/B978-0-12-262503-9.50002-5>
- Goglia, F., Moreno, M., Lanni, A., 1999. Action of thyroid hormones at the cellular level: the mitochondrial target. *FEBS Lett.*, **452**(3):115-120. [http://dx.doi.org/10.1016/S0014-5793\(99\)00642-0](http://dx.doi.org/10.1016/S0014-5793(99)00642-0)
- Graham, M.L., Janecek, J.L., Kittredge, J.A., et al., 2011. The streptozotocin-induced diabetic nude mouse model: differences between animals from different sources. *Comp. Med.*, **61**(4):356-360.
- Griffeth, R.J., Carretero, J., Burks, D.J., 2013. Insulin receptor substrate 2 is required for testicular development. *PLOS ONE*, **8**(5):e62103. <http://dx.doi.org/10.1371/journal.pone.0062103>
- Hage, M., Zantout, M.S., Azar, S.T., 2011. Thyroid disorders and diabetes mellitus. *J. Thyroid Res.*, **2011**:439463. <http://dx.doi.org/10.4061/2011/439463>
- Hayashi, K., Kojima, R., Ito, M., 2006. Strain differences in the diabetogenic activity of streptozotocin in mice. *Biol. Pharm. Bull.*, **29**(6):1110-1119. <http://dx.doi.org/10.1248/bpb.29.1110>
- Hoenig, M., 2002. Comparative aspects of diabetes mellitus in dogs and cats. *Mol. Cell. Endocrinol.*, **197**(1-9):221-229. [http://dx.doi.org/10.1016/S0303-7207\(02\)00264-2](http://dx.doi.org/10.1016/S0303-7207(02)00264-2)
- Hoenig, M., 2014. Carbohydrate metabolism and pathogenesis of diabetes mellitus in dogs and cats. In: Kumar, T.R. (Ed.), *Progress in Molecular Biology and Translational Science. Glucose Homeostasis and the Pathogenesis of Diabetes Mellitus*. Academic Press, Vol. 121, p.377-412. <http://dx.doi.org/10.1016/B978-0-12-800101-1.00012-0>
- Iwen, K.A., Schröder, E., Brabant, G., 2013. Thyroid hormones and the metabolic syndrome. *Eur. Thyroid J.*, **2**(2):83-92. <http://dx.doi.org/10.1159/000351249>
- Kadiyala, R., Peter, R., Okosieme, O.E., 2010. Thyroid dysfunction in patients with diabetes: clinical implications and screening strategies. *Int. J. Clin. Pract.*, **64**(8):1130-1139. <http://dx.doi.org/10.1111/j.1742-1241.2010.02376.x>
- Kianifard, D., Sadrkhanlou, R.A., Hasanzadeh, S., 2012. The ultrastructural changes of the Sertoli and Leydig cells following streptozotocin induced diabetes. *Iran. J. Basic Med. Sci.*, **15**(1):623-635.
- Kim, S.M., Kim, S.C., Chung, I.K., et al., 2012. Antioxidant and protective effects of *Bupleurum falcatum* on the L-thyroxine-induced hyperthyroidism in rats. *Evid.-Based Compl. Altern. Med.*, **2012**:578497. <http://dx.doi.org/10.1155/2012/578497>
- Krassas, G.E., Poppe, K., Glinoe, D., 2010. Thyroid function and human reproductive health. *Endocr. Rev.*, **31**(5):702-755. <http://dx.doi.org/10.1210/er.2009-0041>
- Kühn-Velten, N., Schermer, R., Staib, W., 1984. Effect of streptozotocin-induced hyperglycaemia on androgen-binding protein in rat testis and epididymis. *Diabetologia*, **26**(4):300-303. <http://dx.doi.org/10.1007/BF00283654>
- Kung, A.W.C., Ng, F., 1994. A rat model of thyroid hormone-induced bone loss: effect of antiresorptive agents on regional bone density and osteocalcin gene expression. *Thyroid*, **4**(1):93-98. <http://dx.doi.org/10.1089/thy.1994.4.93>
- Lagu, S., Bhavsar, N.G., Ramachandran, A., 2011. Neonatal thyroid hormone programming decreases adult testes size, Sertoli cell number and sperm mass but does not alter overall premeiotic germ cell number. *Ann. Biol. Res.*, **2**(2):276-289.
- Lederer, R., Rand, J.S., Jonsson, N.N., et al., 2009. Frequency of feline diabetes mellitus and breed predisposition in domestic cats in Australia. *Vet. J.*, **179**(2):254-258. <http://dx.doi.org/10.1016/j.tvjl.2007.09.019>
- Manna, P.R., Kero, J., Tena-Sempere, M., et al., 2001. Assessment of mechanisms of thyroid hormone action in mouse Leydig cells: regulation of the steroidogenic acute regulatory protein, steroidogenesis, and luteinizing hormone receptor function. *Endocrinology*, **142**(1):319-331. <http://dx.doi.org/10.1210/endo.142.1.7900>
- Maran, R., 2003. Thyroid hormones: their role in testicular steroidogenesis. *Arch. Androl.*, **49**(5):375-388. <http://dx.doi.org/10.1080/01485010390204968>
- Maratou, E., Hadjidakis, D.J., Peppas, M., et al., 2010. Studies of insulin resistance in patients with clinical and subclinical hyperthyroidism. *Eur. J. Endocrinol.*, **163**(4):625-630. <http://dx.doi.org/10.1530/EJE-10-0246>
- Mendis-Handagama, S.M., Siril Ariyaratne, H.B., 2005. Leydig cells, thyroid hormones and steroidogenesis. *Indian J. Exp. Biol.*, **43**(11):939-962.
- Messarah, M., Saoudi, M., Boumendjel, A., et al., 2011. Oxidative stress induced by thyroid dysfunction in rat erythrocytes and heart. *Environ. Toxicol. Pharmacol.*, **31**(1):33-41. <http://dx.doi.org/10.1016/j.etap.2010.09.003>
- Mouradian, M., Abourizk, N., 1983. Diabetes mellitus and thyroid disease. *Diabetes Care*, **6**(5):512-520.
- Mulholland, J., Mallidis, C., Agbaje, I., et al., 2011. Male diabetes mellitus and assisted reproduction treatment outcome. *Reprod. Biomed.*, **22**(2):215-219. <http://dx.doi.org/10.1016/j.rbmo.2010.10.005>
- Navarro-Casado, L., Juncos-Tobarra, M.A., Cháfer-Rudilla, M., et al., 2010. Effect of experimental diabetes and STZ on male fertility capacity. Study in rats. *J. Androl.*, **31**(6):584-592. <http://dx.doi.org/10.2164/jandrol.108.007260>
- Oatley, M.J., Racicot, K.E., Oatley, J.M., 2011. Sertoli cells dictate spermatogonial stem cell niches in the mouse testis. *Biol. Reprod.*, **84**(4):639-645. <http://dx.doi.org/10.1095/biolreprod.110.087320>
- O'Meara, N., Blackman, J., Sturis, J., et al., 1993. Alterations in the kinetics of C-peptide and insulin secretion in hyperthyroidism. *J. Clin. Endocrinol. Metab.*, **76**(1):79-84. <http://dx.doi.org/10.1210/jcem.76.1.8421108>
- Pereira, B.M.J., Balasubramanian, K., Govindarajulu, P., 1984. Thyroid epididymal relationship: II. Influence of hyperthyroidism on epididymal lipids. *Biochim. Biophys.*

- Acta (BBA)-Lipids Lipid Metab.*, **792**(2):207-213.
[http://dx.doi.org/10.1016/0005-2760\(84\)90224-8](http://dx.doi.org/10.1016/0005-2760(84)90224-8)
- Radetti, G., Paganini, C., Gentili, L., et al., 1994. Altered adrenal and thyroid function in children with insulin-dependent diabetes mellitus. *Acta Diabetol.*, **31**(3):138-140.
<http://dx.doi.org/10.1007/BF00570367>
- Rousanthisuk, W., Watanakejorn, P., Tunlakit, M., et al., 2006. Hyperthyroidism induces glucose intolerance by lowering both insulin secretion and peripheral insulin sensitivity. *J. Med. Assoc. Thai*, **89**(Suppl. 5):S133-S140.
- Russell, L.D., 1990. *Histological and Histopathological Evaluation of the Testis*. Cache River Press, Clearwater, Florida.
- Ruszkowska-Ciastek, B., Sokup, A., Socha, M.W., et al., 2014. A preliminary evaluation of VEGF-A, VEGFR1 and VEGFR2 in patients with well-controlled type 2 diabetes mellitus. *J. Zhejiang Univ.-Sci. B (Biomed. & Biotechnol.)*, **15**(6):575-581.
<http://dx.doi.org/10.1631/jzus.B1400024>
- Sahoo, D.K., Roy, A., 2012. Compromised rat testicular antioxidant defence system by hypothyroidism before puberty. *Int. J. Endocrinol.*, **2012**:637825.
<http://dx.doi.org/10.1155/2012/637825>
- Sahoo, D.K., Roy, A., Bhanja, S., et al., 2008. Hypothyroidism impairs antioxidant defence system and testicular physiology during development and maturation. *Gen. Comp. Endocrinol.*, **156**(1):63-70.
<http://dx.doi.org/10.1016/j.ygcn.2007.11.007>
- Schneider, G., Kopach, K., Ohanian, H., et al., 1979. The hypothalamic-pituitary-gonadal axis during hyperthyroidism in the rat. *Endocrinology*, **105**(3):674-679.
- Schoeller, E.L., Albanna, G., Frolova, A.I., et al., 2012. Insulin rescues impaired spermatogenesis via the hypothalamic-pituitary-gonadal axis in Akita diabetic mice and restores male fertility. *Diabetes*, **61**(7):1869-1878.
<http://dx.doi.org/10.2337/db11-1527>
- Shaikh, S.B., Haji, I.M., Doddamani, P., et al., 2014. A study of autoimmune polyglandular syndrome (APS) in patients with type1 diabetes mellitus (T1DM) followed up at a tertiary care hospital. *J. Clin. Diagn. Res.*, **8**(2):70-72.
<http://dx.doi.org/10.7860/JCDR/2014/7013.4011>
- Singh, R., Beigh, S.A., 2013. Diseases of thyroid in animals and their management. In: Payan-Carreira, R. (Ed.), *Insights from Veterinary Medicine*. InTech.
<http://dx.doi.org/10.5772/55377>
- Singh, S., Malini, T., Rengarajan, S., et al., 2009. Impact of experimental diabetes and insulin replacement on epididymal secretory products and sperm maturation in albino rats. *J. Cell. Biochem.*, **108**(5):1094-1101.
<http://dx.doi.org/10.1002/jcb.22337>
- Soudamani, S., Malini, T., Balasubramanian, K., 2005. Effects of streptozotocin-diabetes and insulin replacement on the epididymis of prepubertal rats: histological and histomorphometric studies. *Endocr. Res.*, **31**(2):81-98.
<http://dx.doi.org/10.1080/07435800500229193>
- Taniyama, H., Shirakawa, T., Furuoka, H., et al., 1993. Spontaneous diabetes mellitus in young cattle: histologic, immunohistochemical, and electron microscopic studies of the islets of Langerhans. *Vet. Pathol.*, **30**(1):46-54.
<http://dx.doi.org/10.1177/030098589303000106>
- van Haaster, L.H., de Jong, F.H., Docter, R., et al., 1993. High neonatal triiodothyronine levels reduce the period of Sertoli cell proliferation and accelerate tubular lumen formation in the rat testis, and increase serum inhibin levels. *Endocrinology*, **133**(2):755-760.
<http://dx.doi.org/10.1210/endo.133.2.8344214>
- Wu, P., 2000. Thyroid disease and diabetes. *Clin. Diabetes*, **18**(1):38-39.
- Zamoner, A., Barreto, K.P., Wilhelm Filho, D., et al., 2007. Hyperthyroidism in the developing rat testis is associated with oxidative stress and hyperphosphorylated vimentin accumulation. *Mol. Cell. Endocrinol.*, **267**(1-2):116-126.
<http://dx.doi.org/10.1016/j.mce.2007.01.005>
- Zhao, H., Wang, Z.S., Zou, D.H., et al., 2003. Cytological changes in testes of male rats with short-term diabetes mellitus. *Reprod. Contrac.*, **1**:002 (in Chinese).

中文概要

题目: 并发糖尿病和甲状腺功能亢进对雄性动物睾丸和附睾组织形态学及类固醇激素合成的作用

目的: 评估糖尿病和甲状腺功能亢进对雄性动物睾丸和附睾组织形态学及类固醇激素合成的影响, 并初步探讨其作用机制。

创新点: 以小鼠为模型, 首次研究并发糖尿病和甲状腺功能亢进对雄性哺乳动物睾丸、附睾发育和类固醇激素合成的影响。

方法: 32 只 ICR 品系小鼠分为四组: 对照组 (C)、糖尿病组 (D)、糖尿病+甲亢组 (DH) 和甲亢组 (H)。D 组小鼠以 200 mg/kg 剂量单次腹腔内注射链脲佐菌素 (STZ), 诱导糖尿病成功。另对其中一半以 0.3 mg/kg 剂量每天注射甲状腺素, 组成 DH 组。小鼠试验结束后, 采集睾丸、附睾和血液, 并离心分离获得血清。睾丸和附睾用 4% (0.04 g/ml) 多聚甲醛固定, 并用苏木精-伊红染色法 (H & E) 观察睾丸和附睾组织形态学变化, 用放射免疫测定 (RIA) 试剂盒检测血清中睾酮、促甲状腺激素 (TSH)、胰岛素、甲状腺素 (T4) 和三碘甲状腺原氨酸 (T3) 的含量并进行分析。

结论: D 和 DH 组小鼠的体重、睾丸和附睾的重量显著降低。相比于正常甲亢或糖尿病小鼠, DH 组中血糖水平显著升高。甲状腺激素可能是通过改变糖尿病患者的血清血糖水平对血糖稳态产生瞬时影响。组织形态学分析结果显示, 在 DH 和 H 组小鼠睾丸中, 输精管管腔增大, 上皮厚度减少, 睾丸生殖干细胞发生萎缩性变化。DH 组小鼠的附睾头呈现主细胞压实、纤毛、脂质空泡化和炎症浸润现象。在附睾尾部观察到了小管完整性受损、透明细胞聚积和细胞脱落, 并发现圆形精子。对于 DH 和 H 组, 甲亢提高了小鼠血清睾酮水平, 并损害了附睾的组织形态。总之, 本试验模拟了多腺体自身免疫综合征对雄性繁殖的影响, 这将有助于更好地了解男性并发糖尿病和甲亢患者不育的原因。

关键词: 糖尿病; 甲亢; 睾丸和附睾形态